

بِسْمِ اللَّهِ الرَّحْمَنِ الرَّحِيمِ

Imaging of CPA & IAC Lesions

Dr. Mohamad Hasan Alkousy

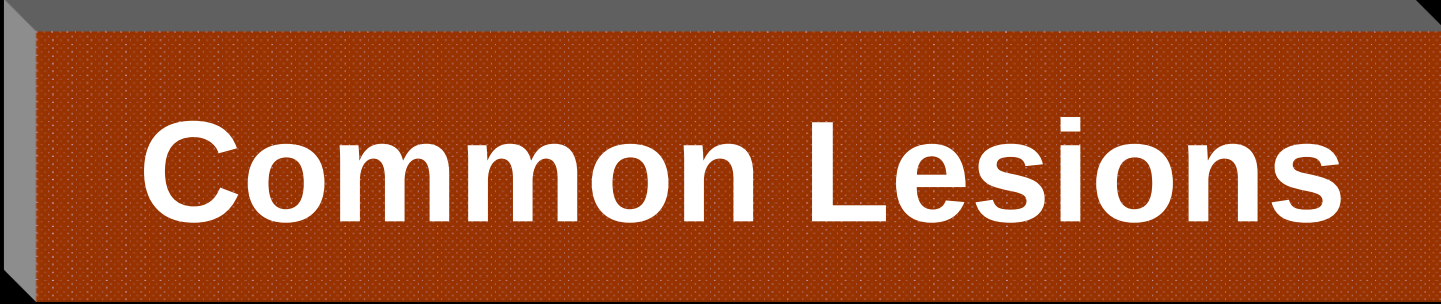

Common Lesions

VC N. Schwannoma



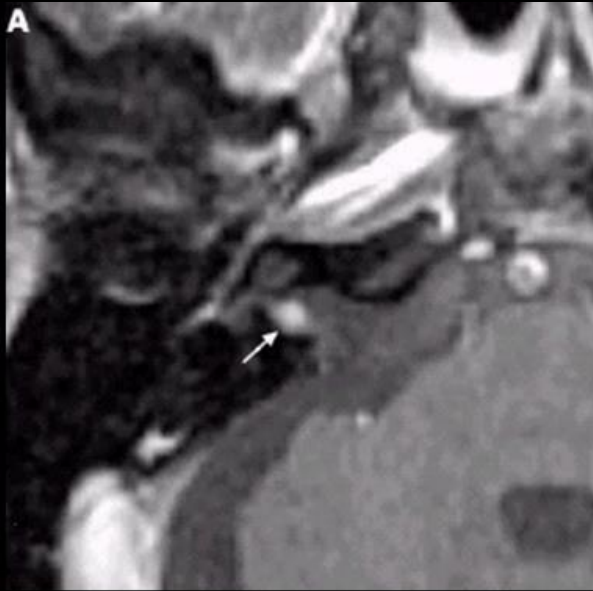

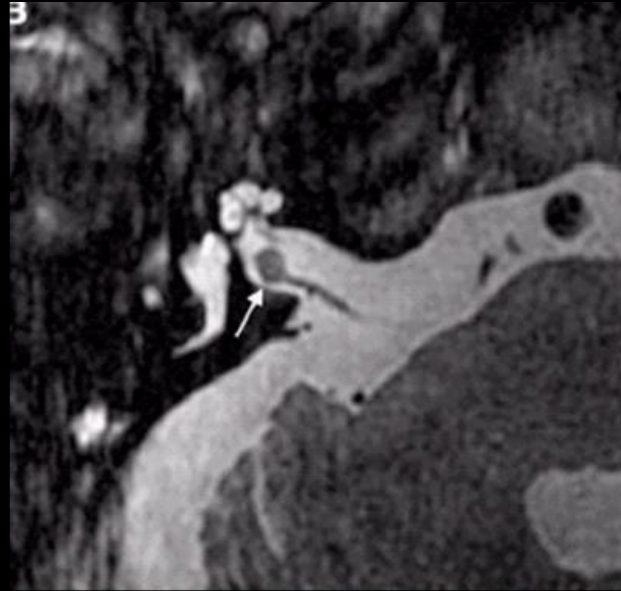

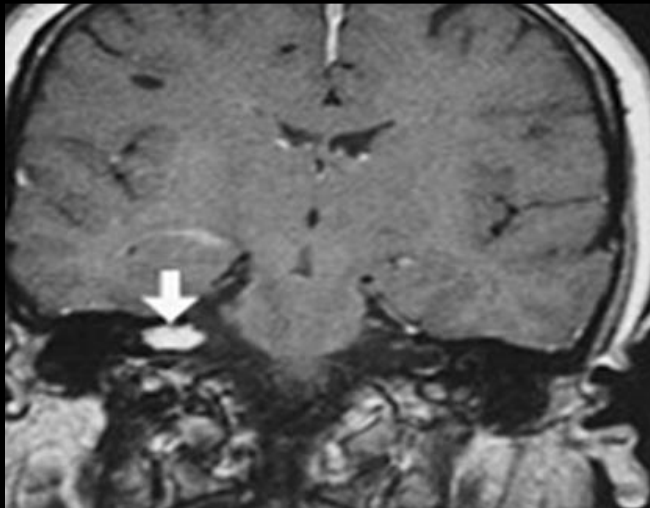

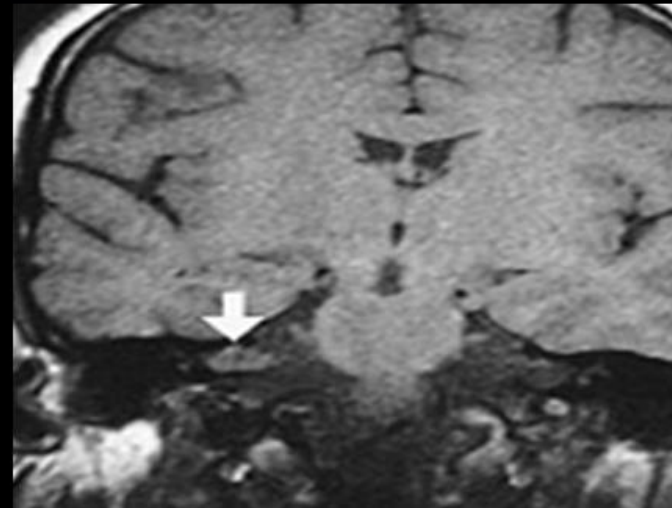

VC N. Schwannoma



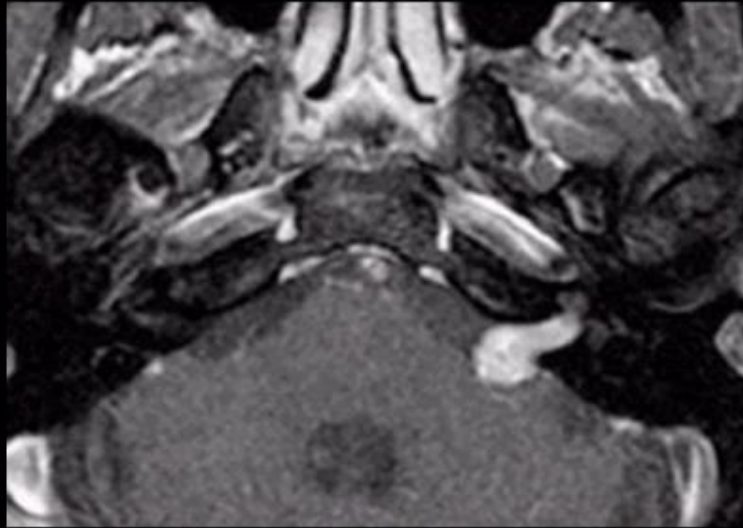

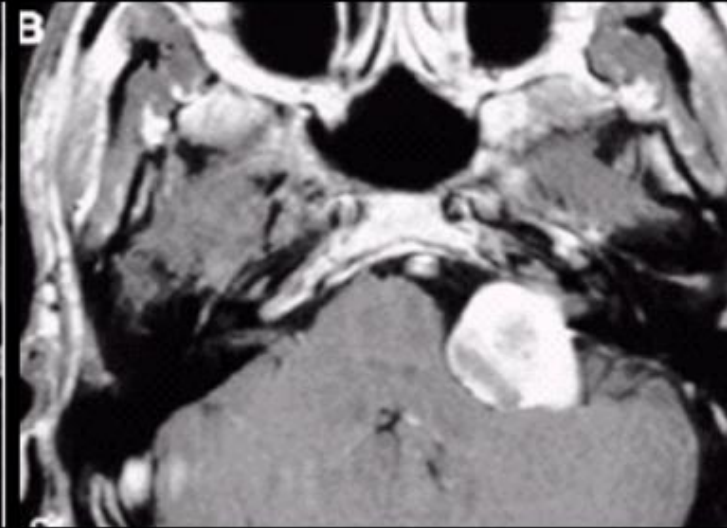

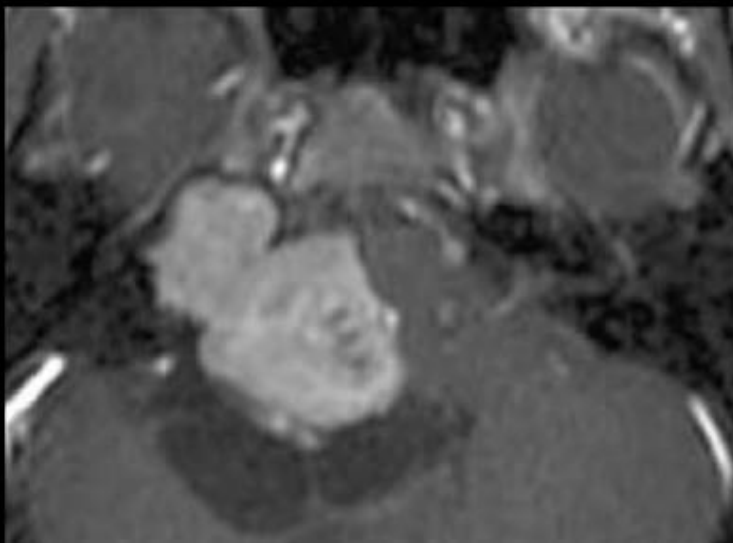

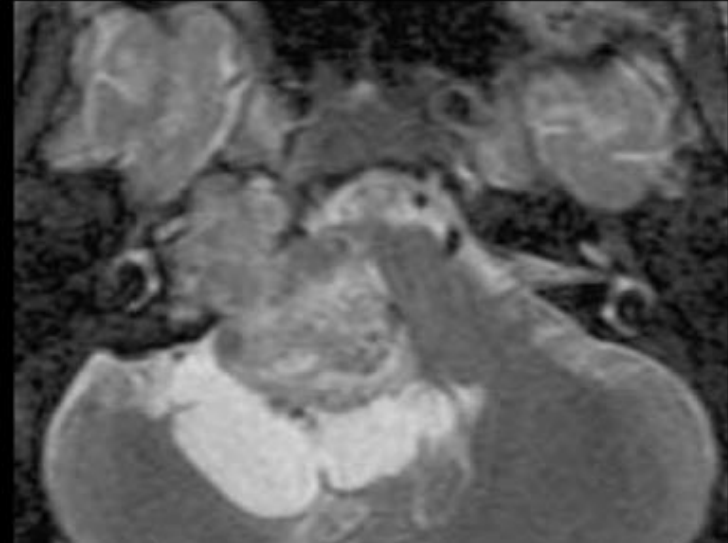

CPA Meningioma



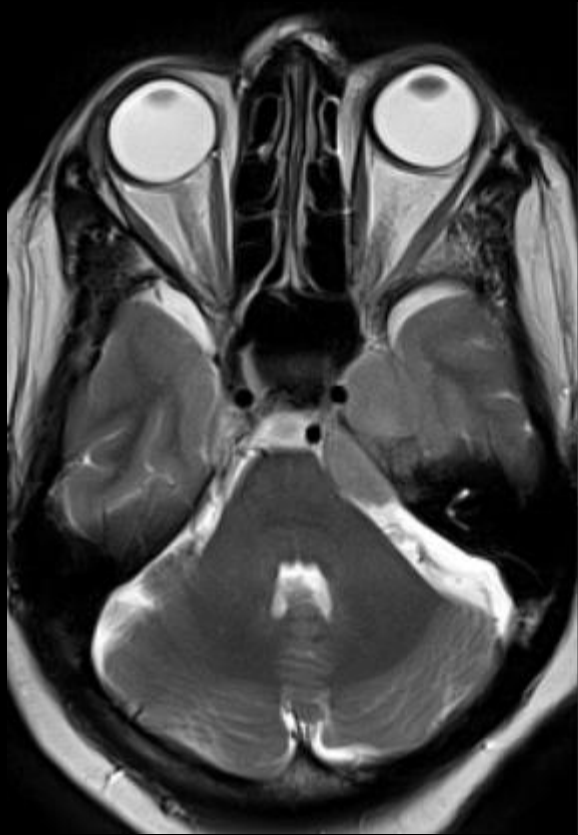

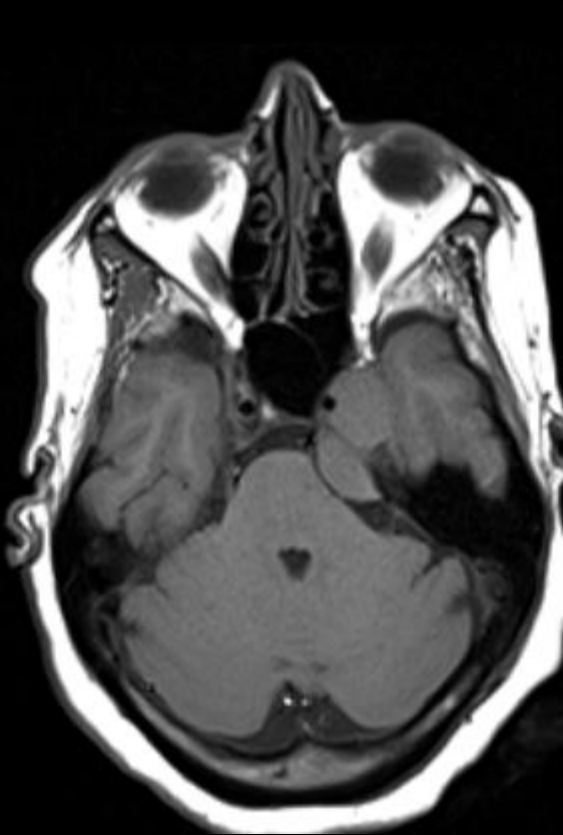

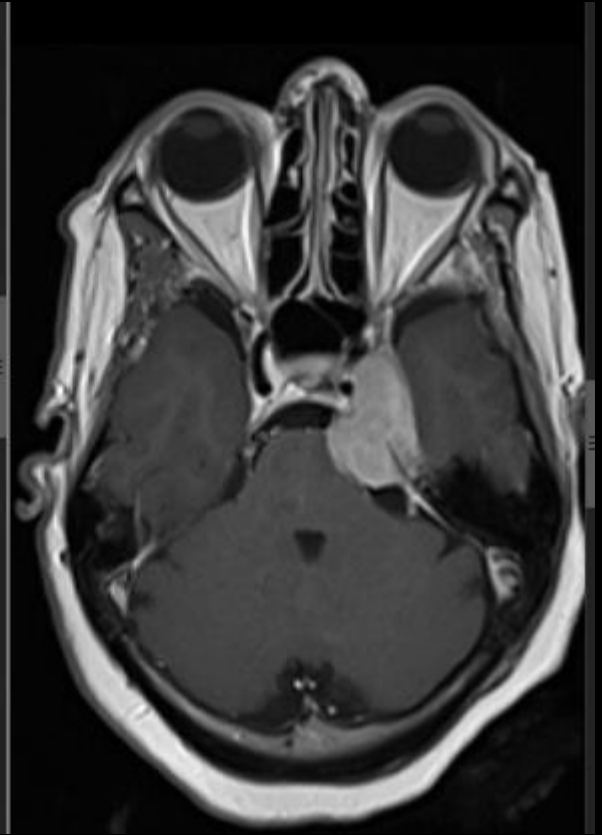

CPA Meningioma



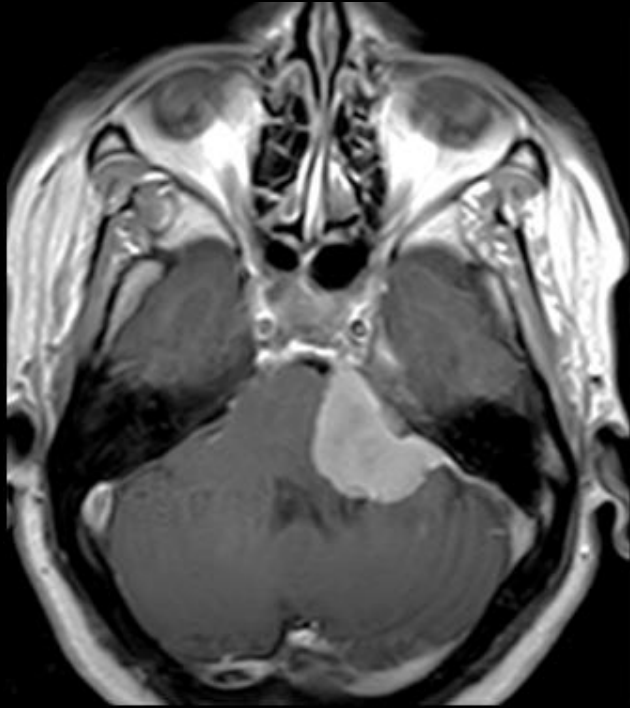

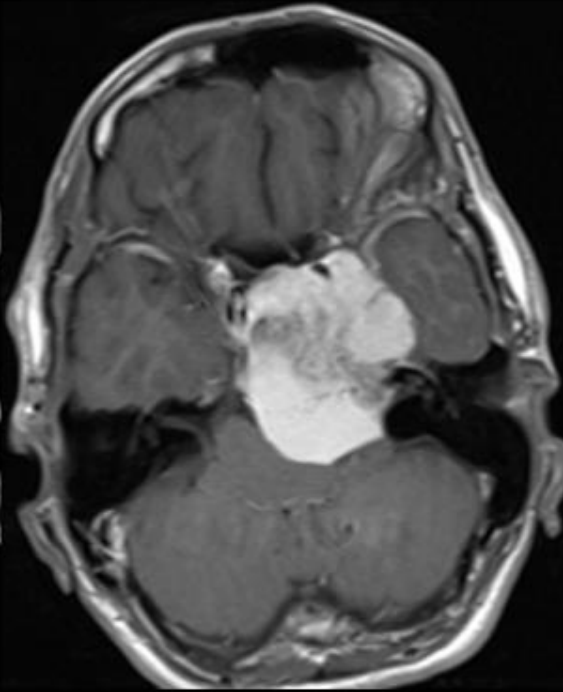

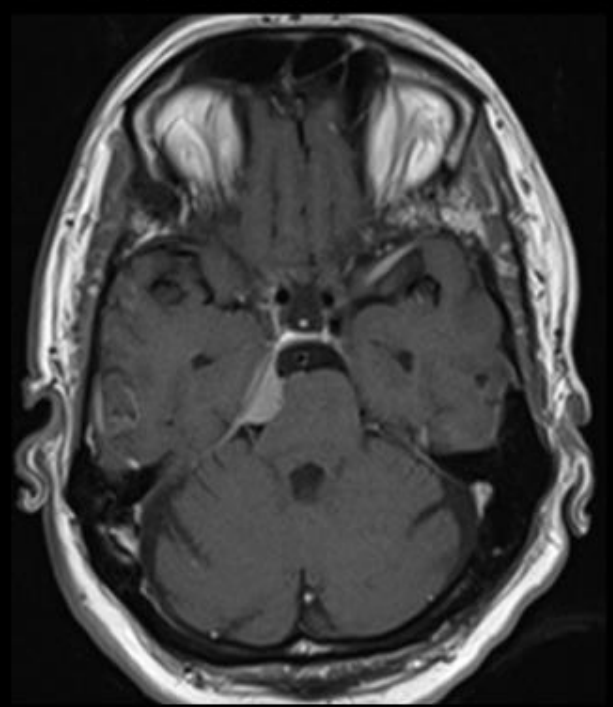

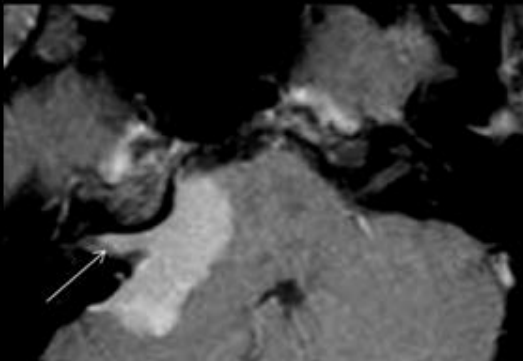

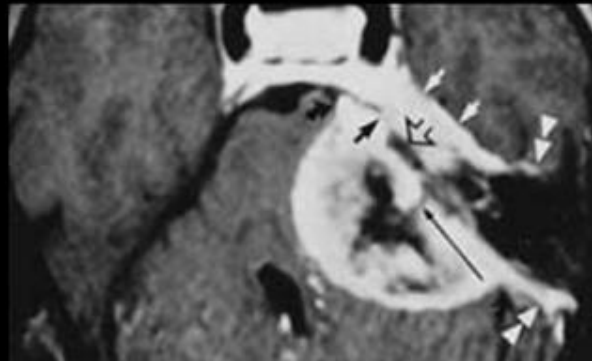

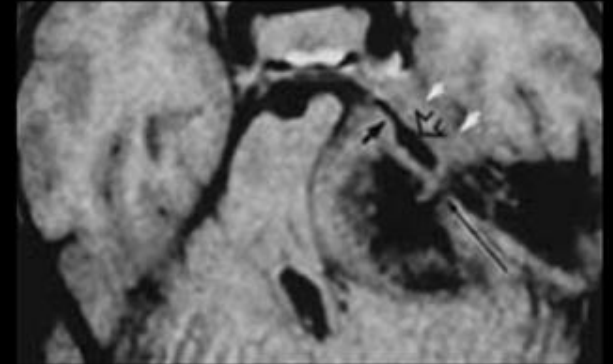

CPA Epidermoid Cyst



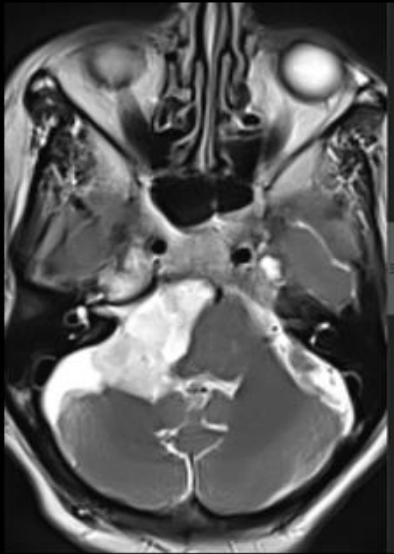

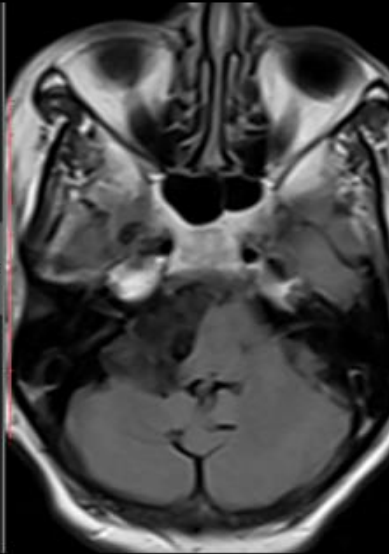

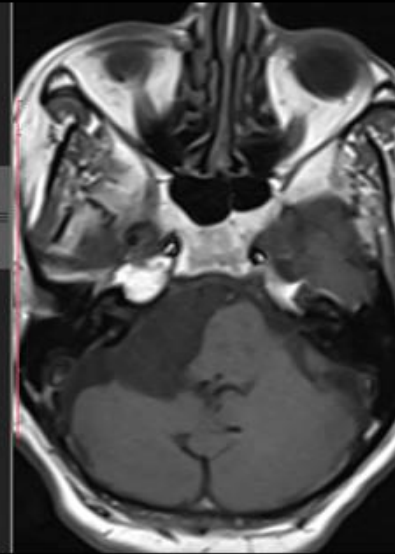

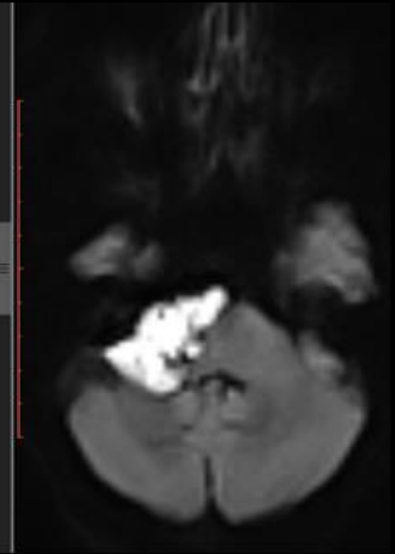

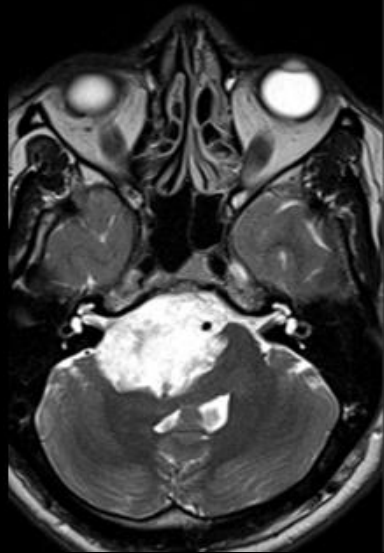

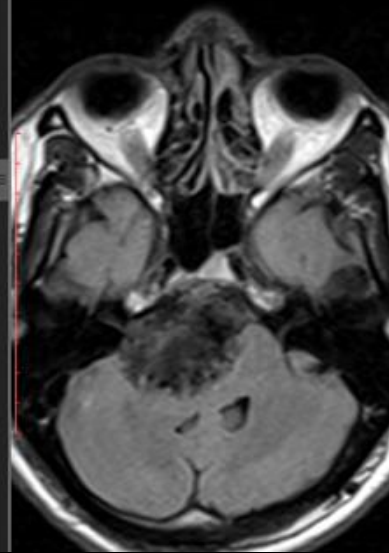

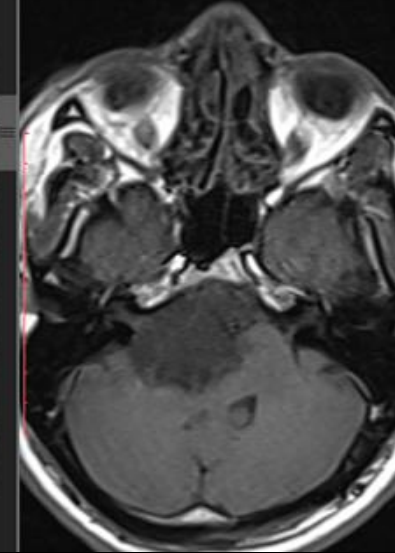

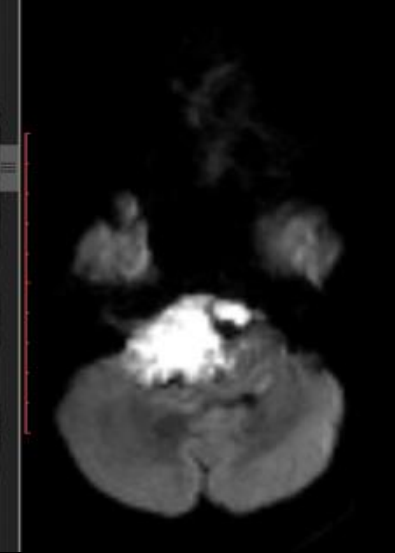

CPA Arachnoid Cyst



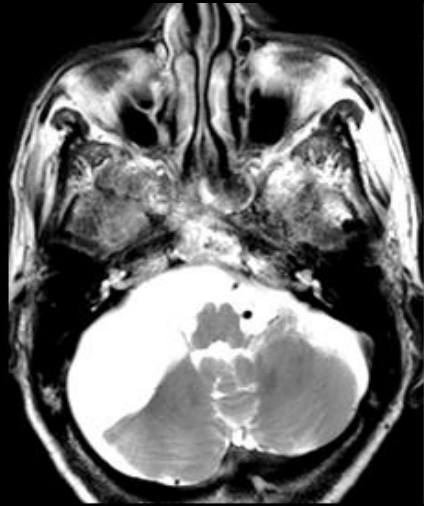

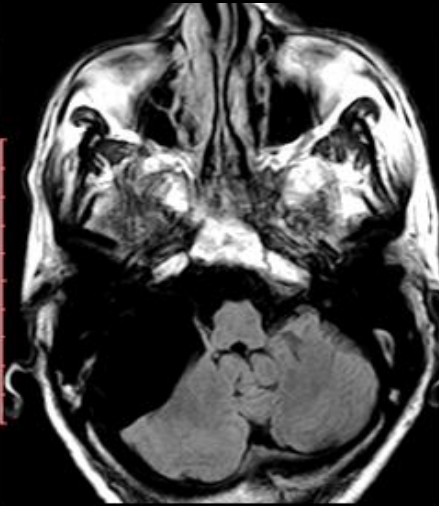

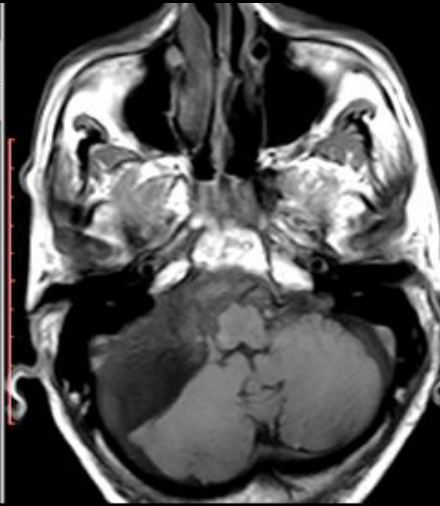

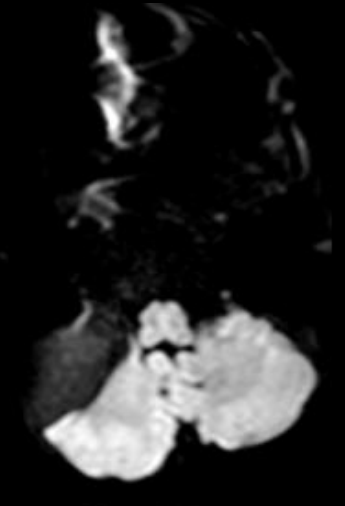

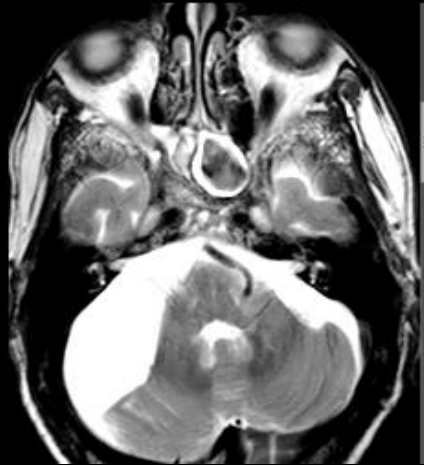

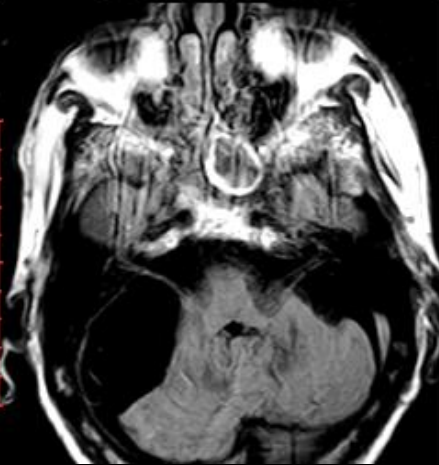

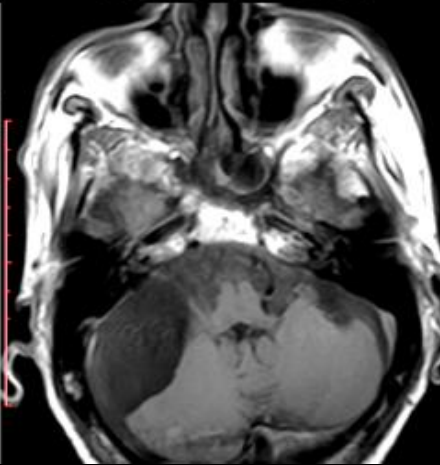

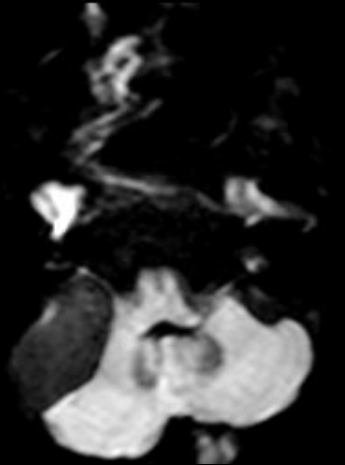

Ependymoma

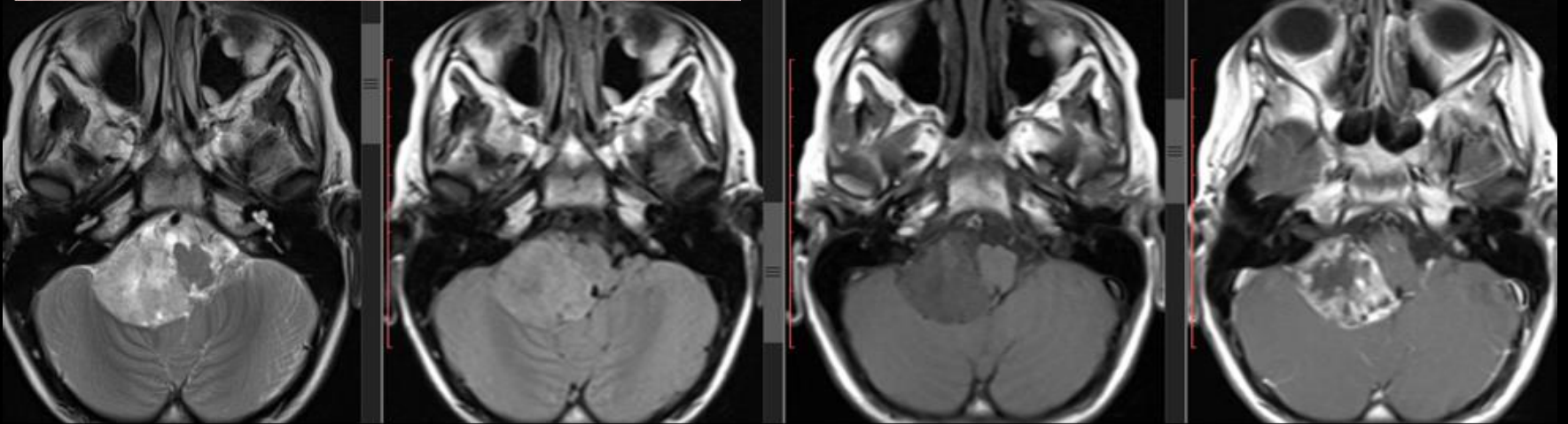

Medulloblastoma

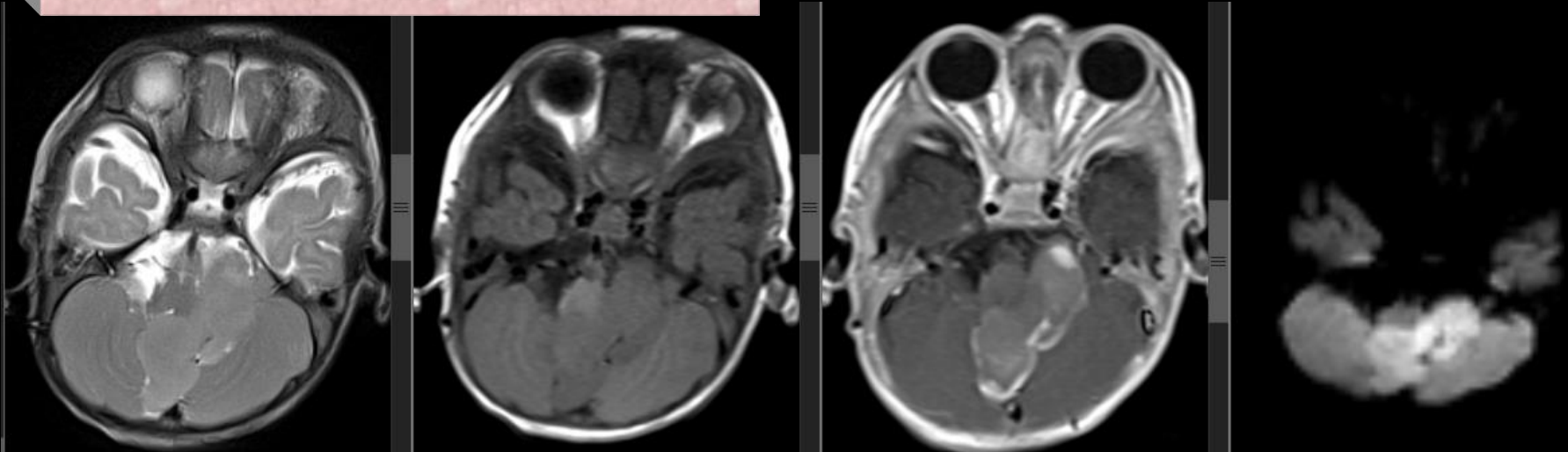

Less Common Lesions

Trigeminal N. Schwannoma



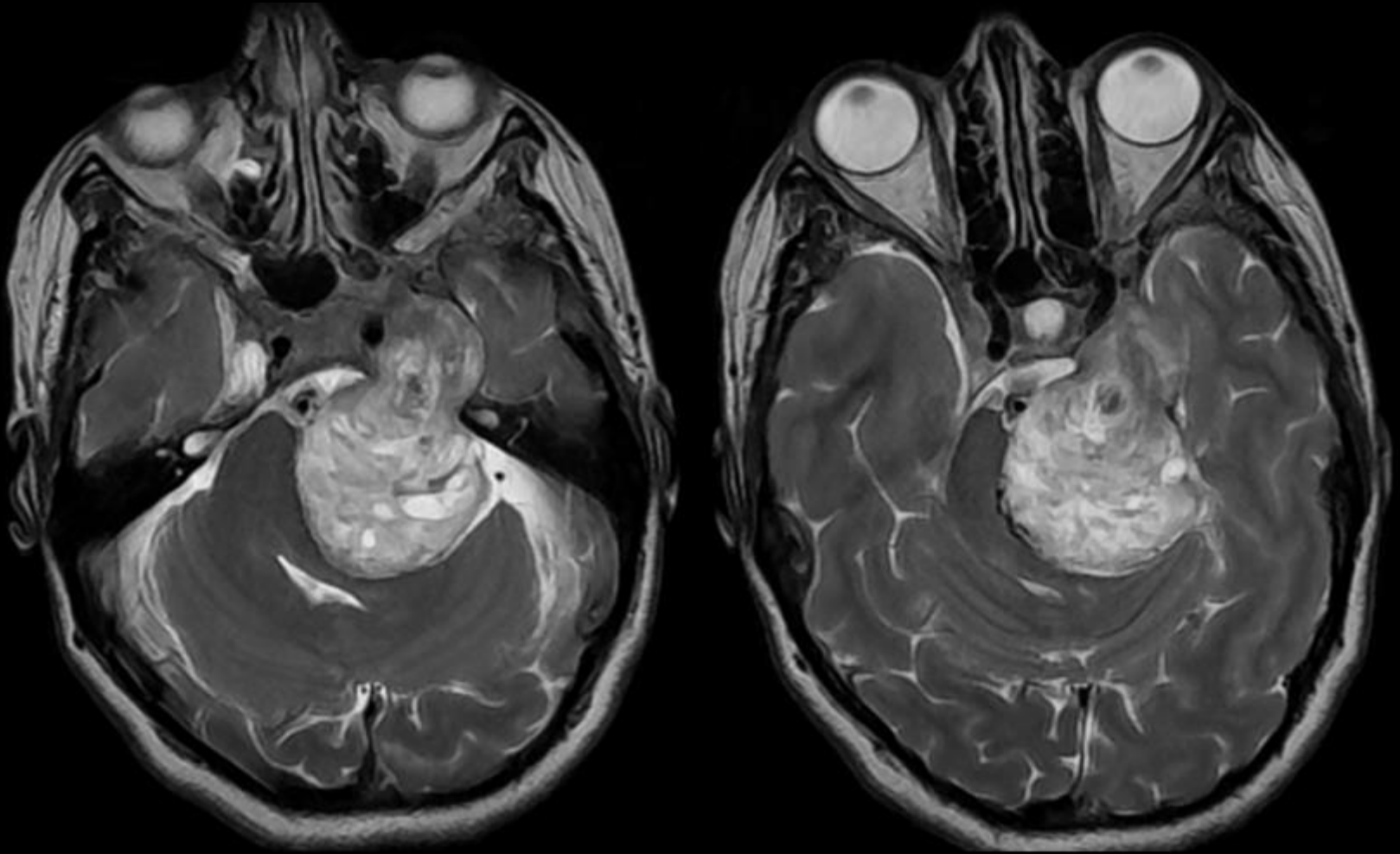

Vagus N. Schwannoma



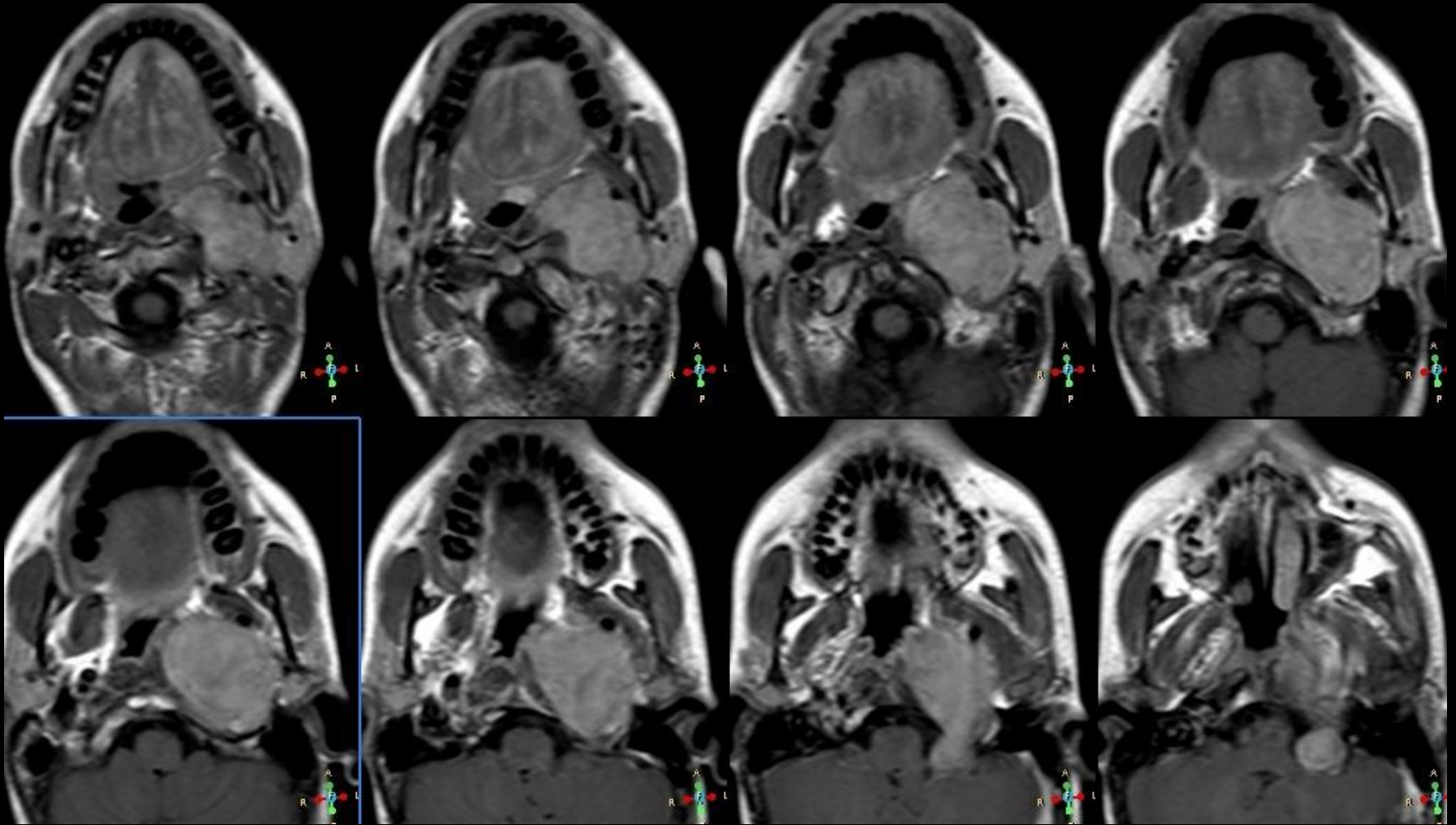

Neurofibromatosis



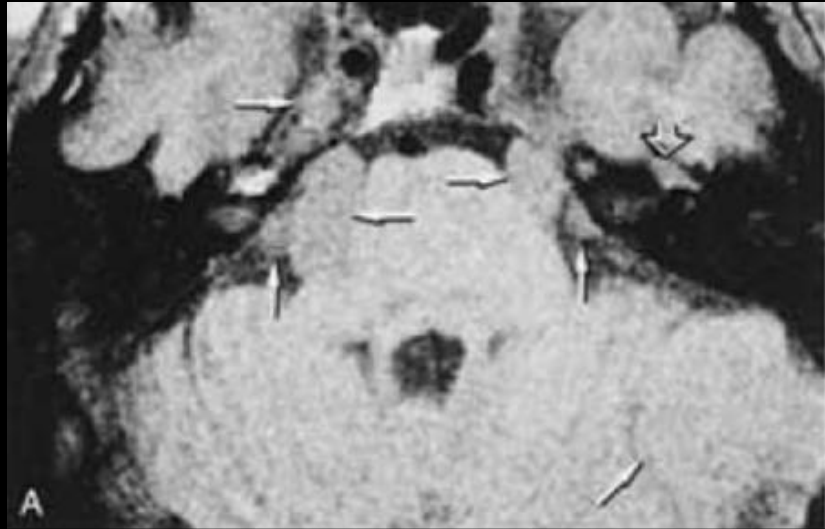

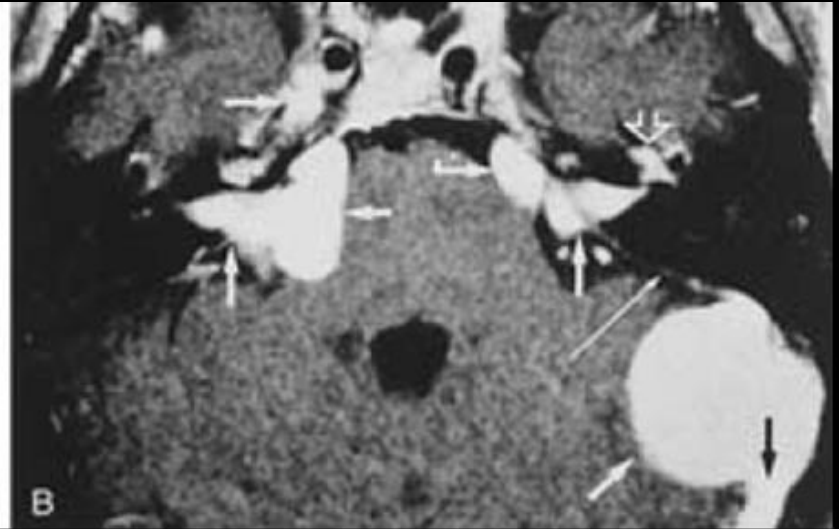

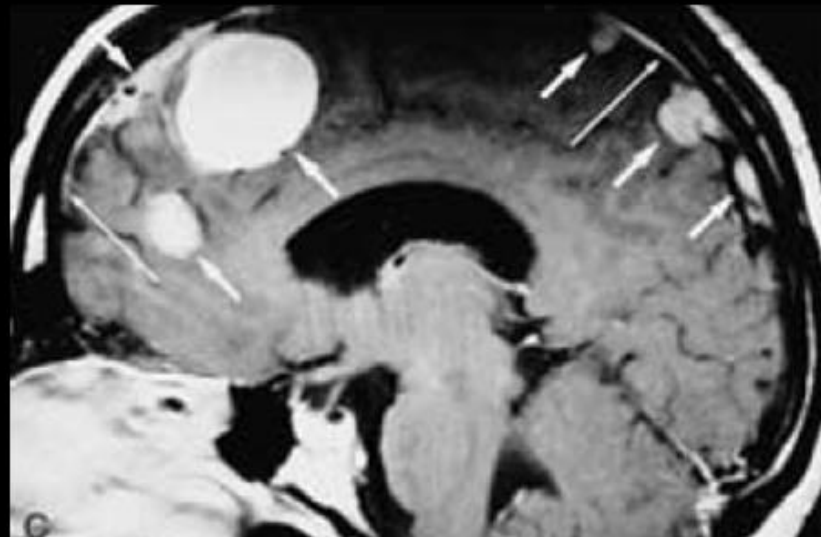

Glomus Jugulare

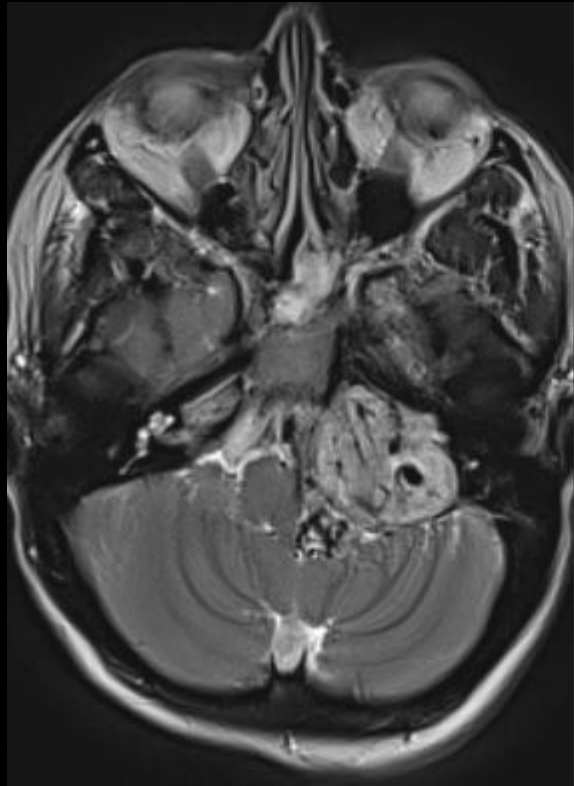

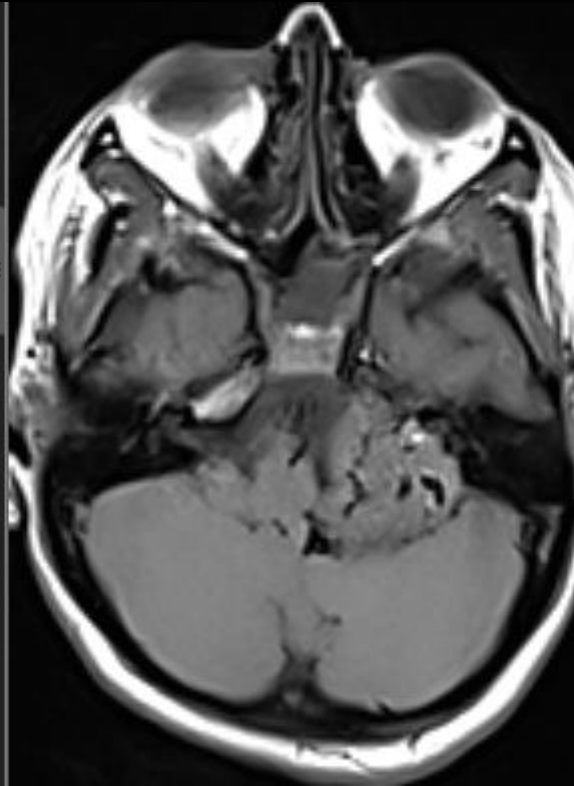

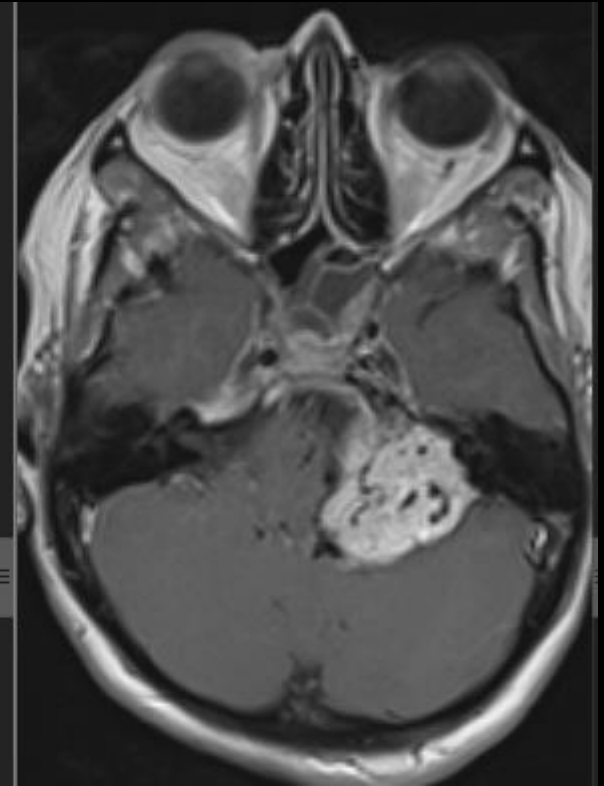

Neuroglial Cyst



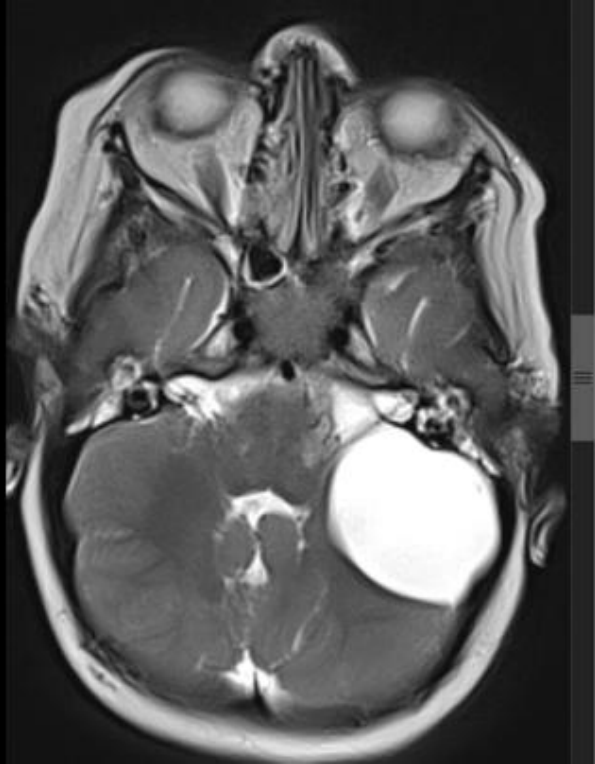

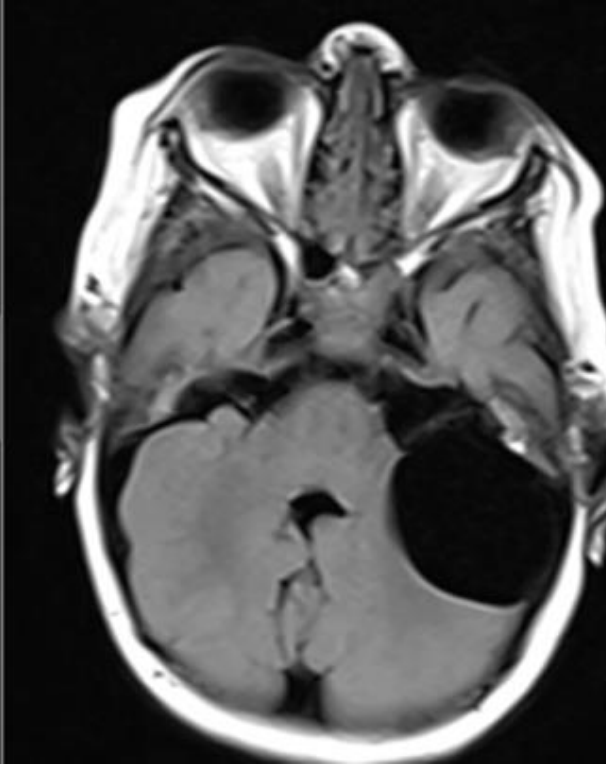

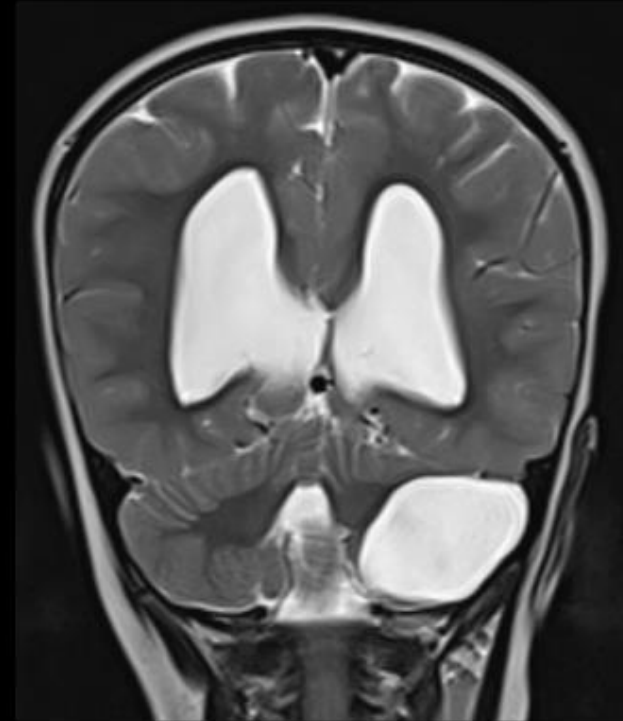

Rare Lesions

Facial N. Schwannoma



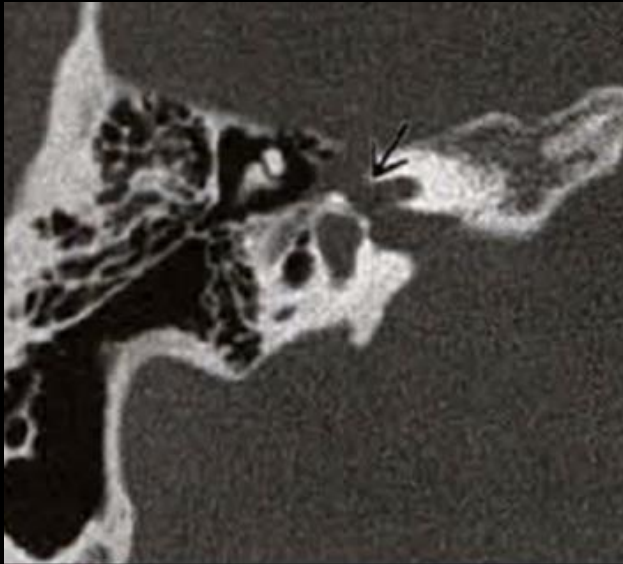

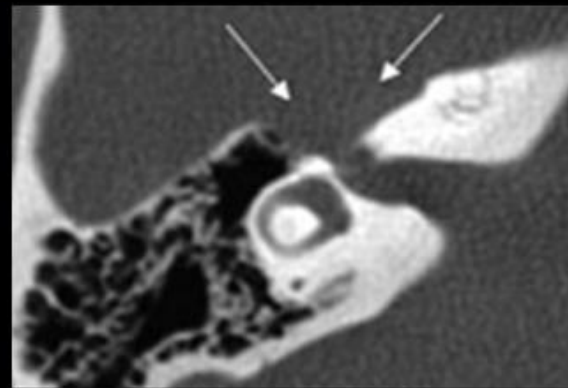

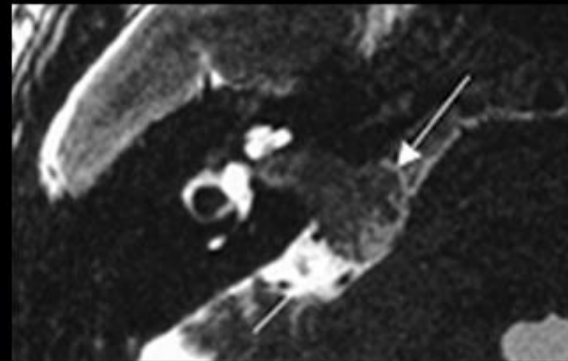

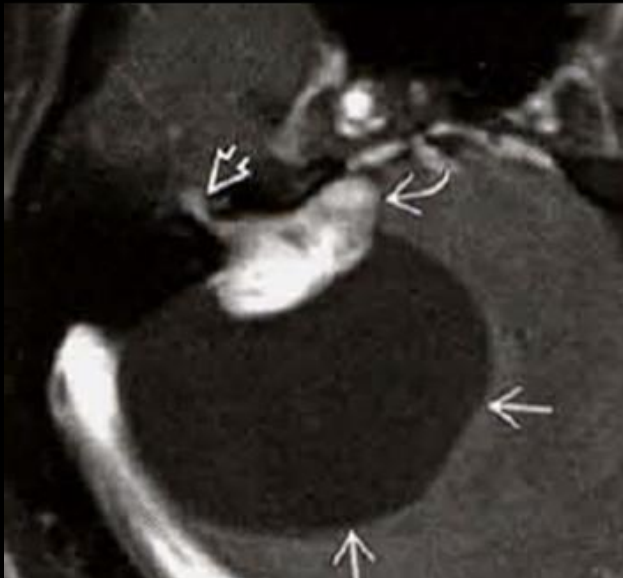

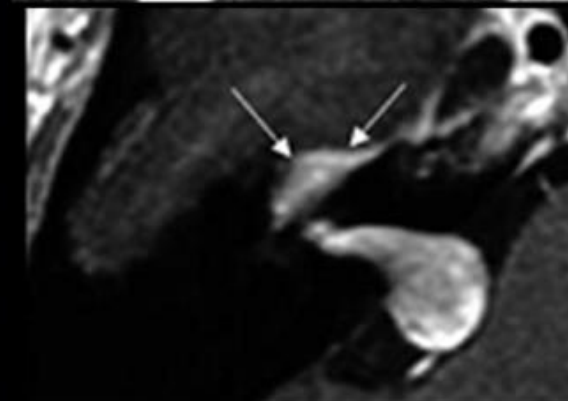

Endolymphatic Sac T.



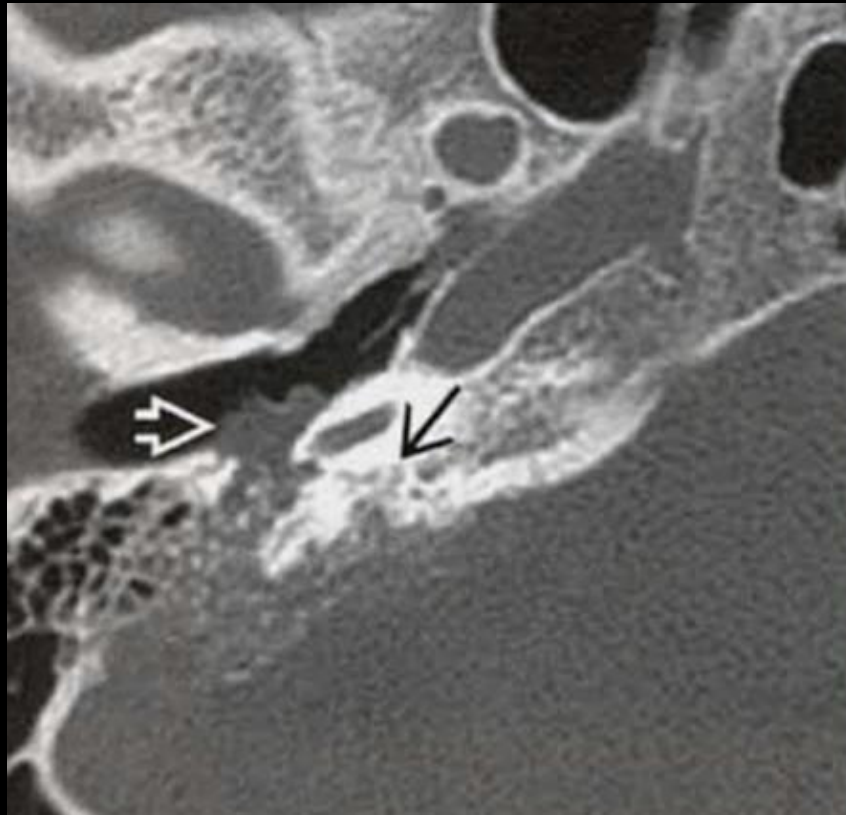

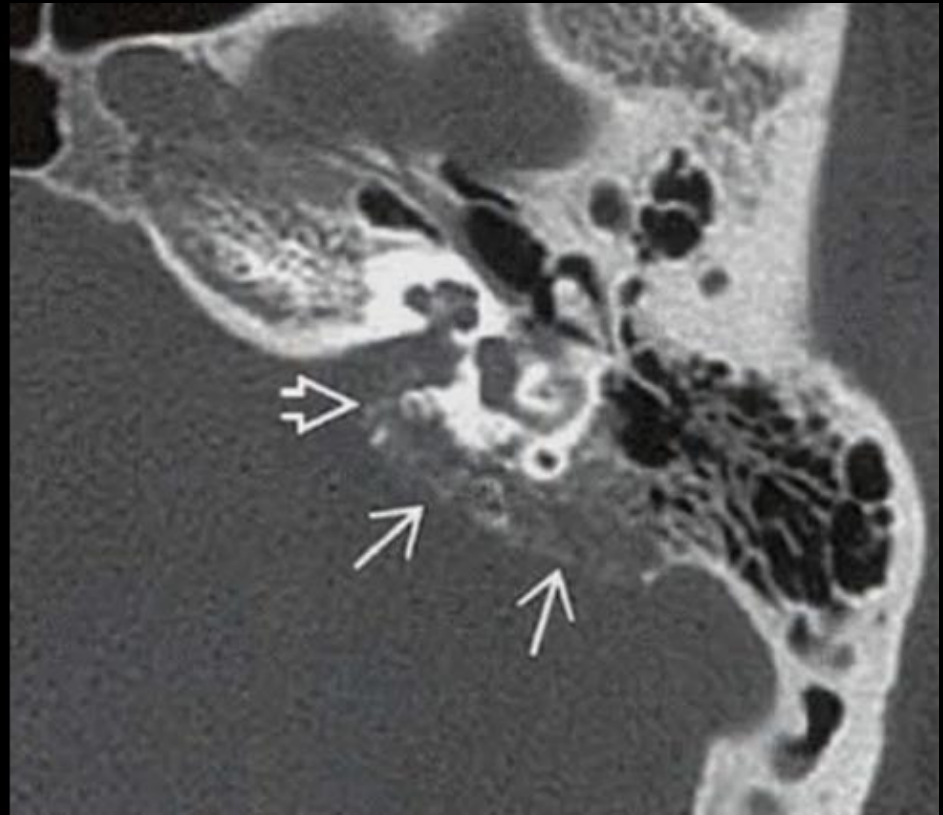

Endolymphatic Sac T.



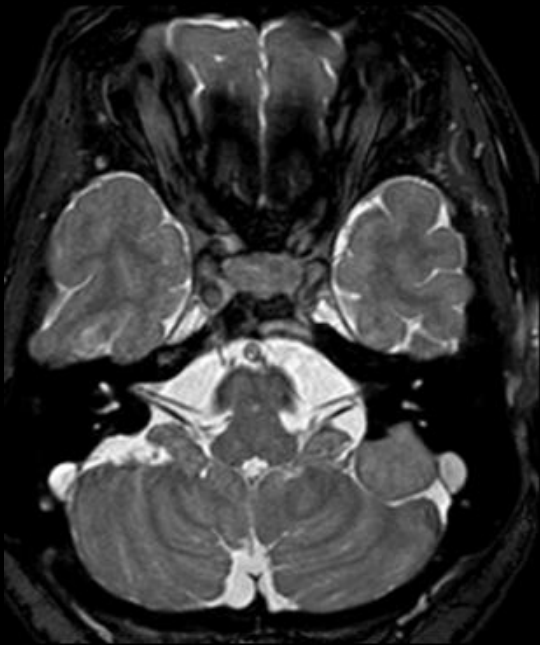

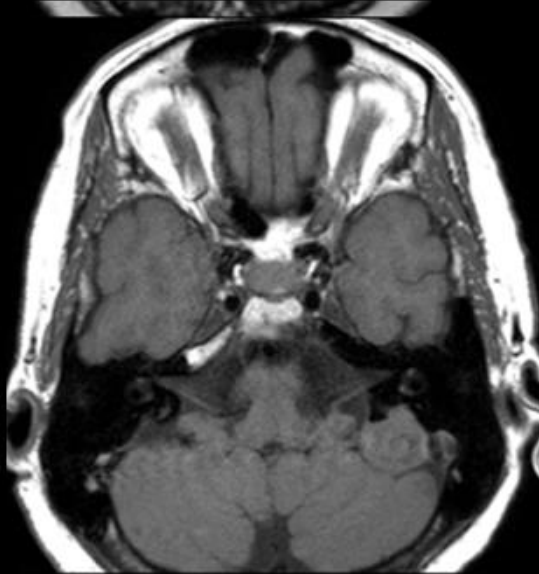

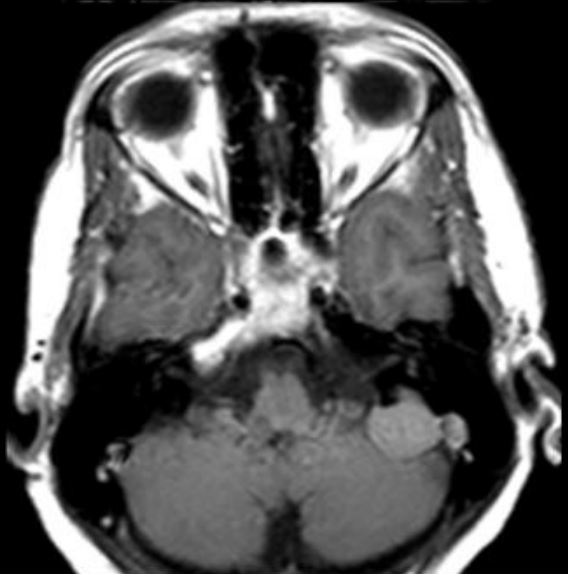

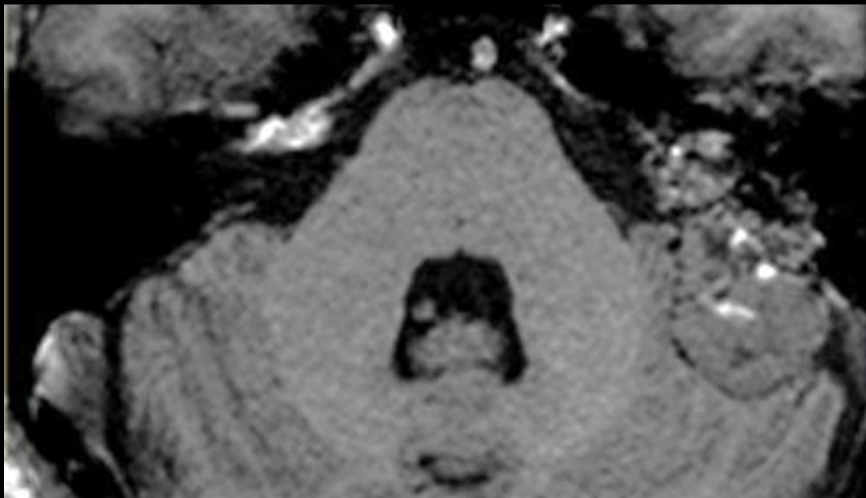

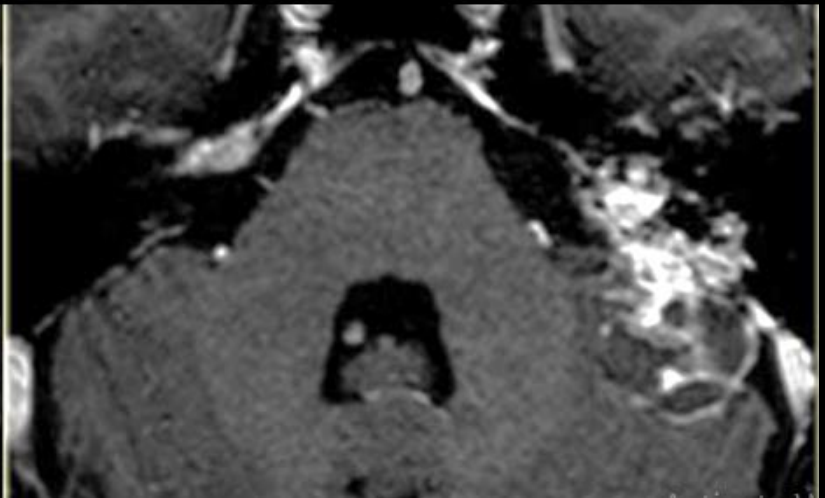

F. of Luschka diverticulum



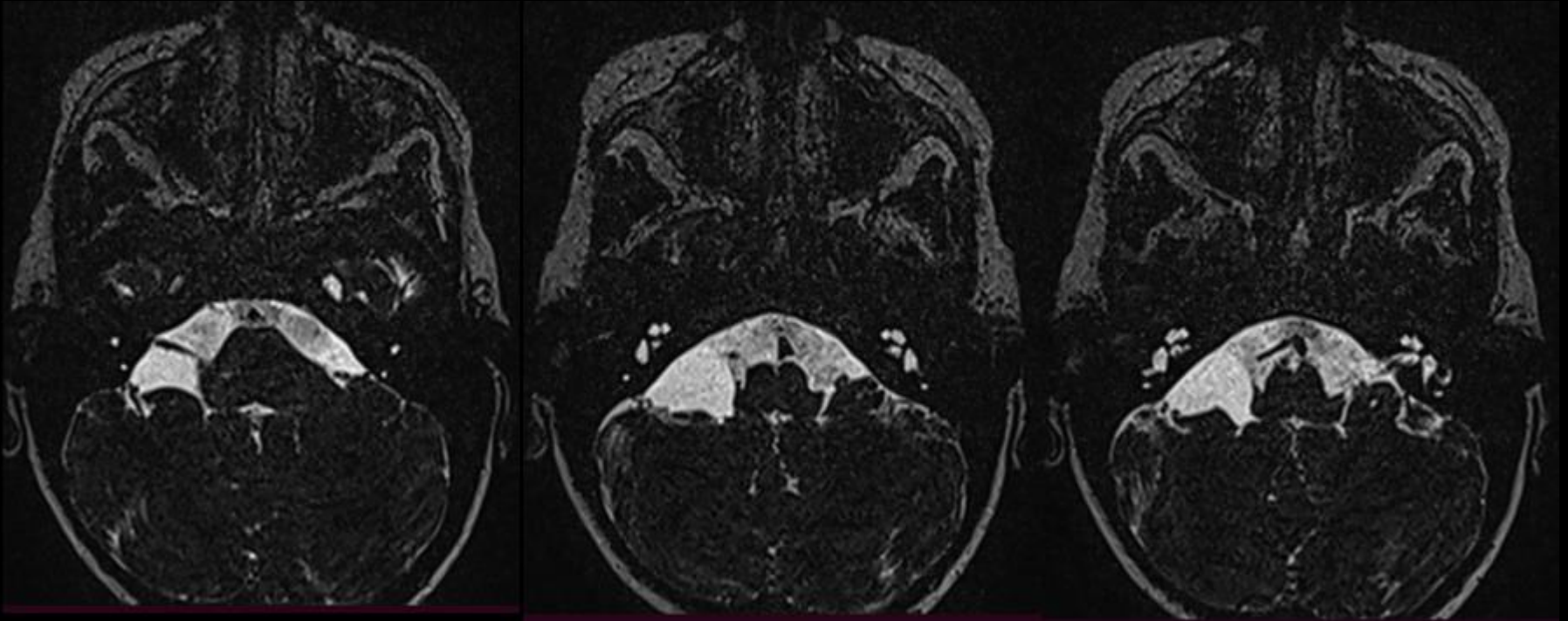

CPA Lipoma



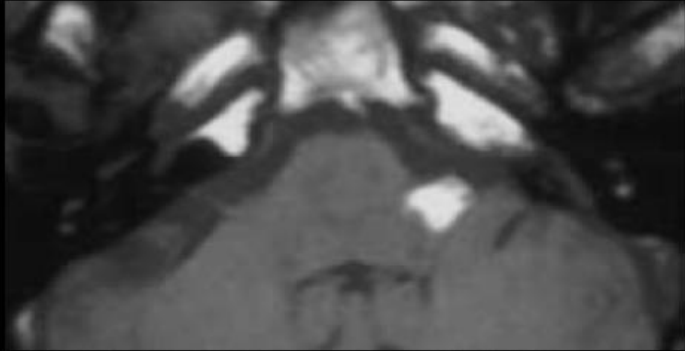

T1



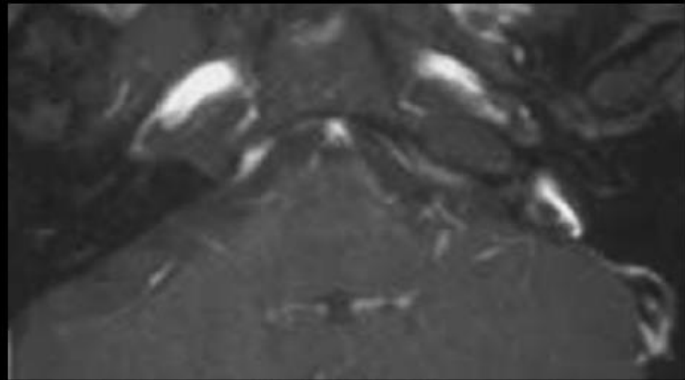

T1 FS

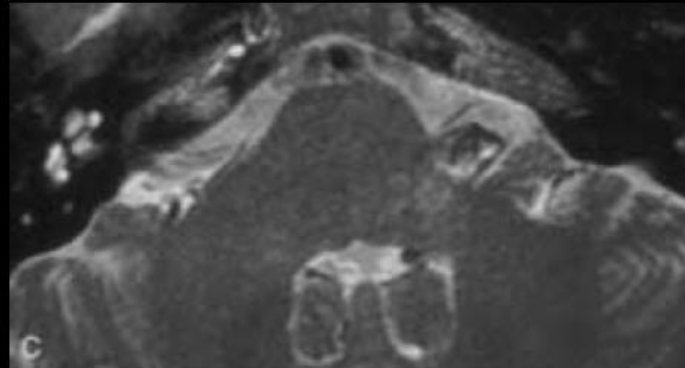

T2

IAC Lipoma



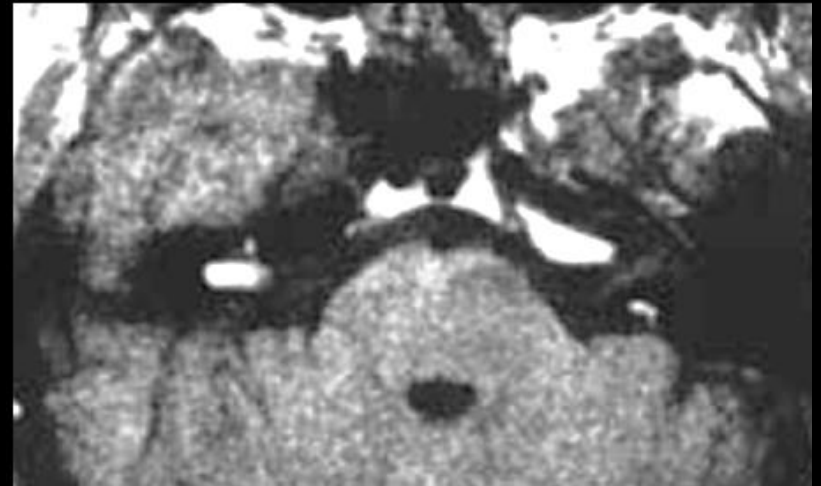

IAC Hemangioma



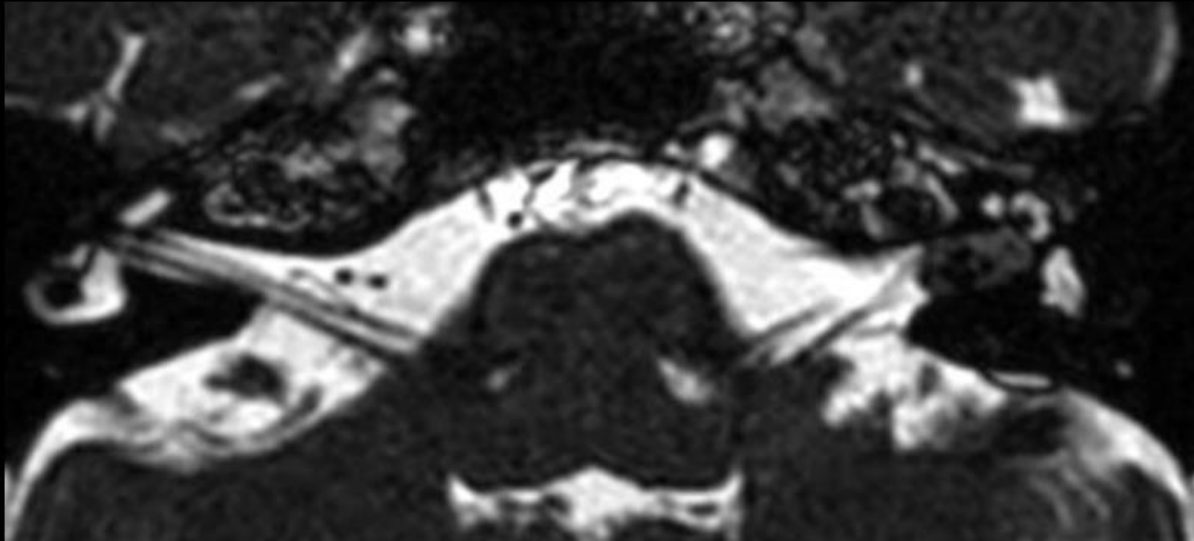

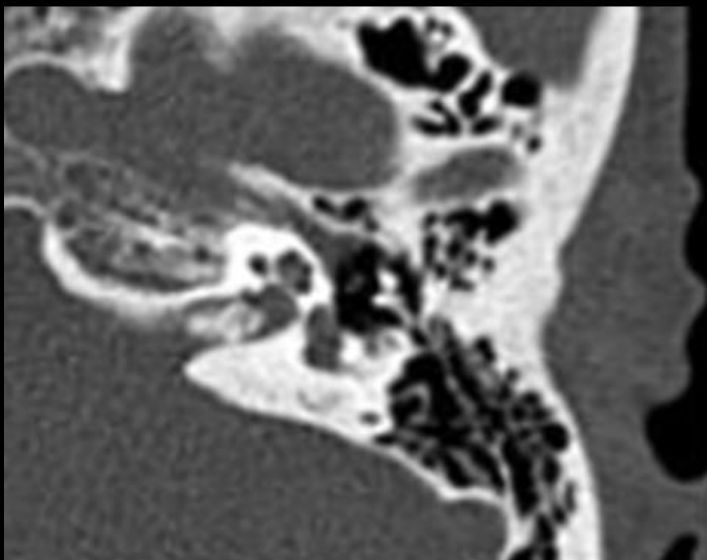

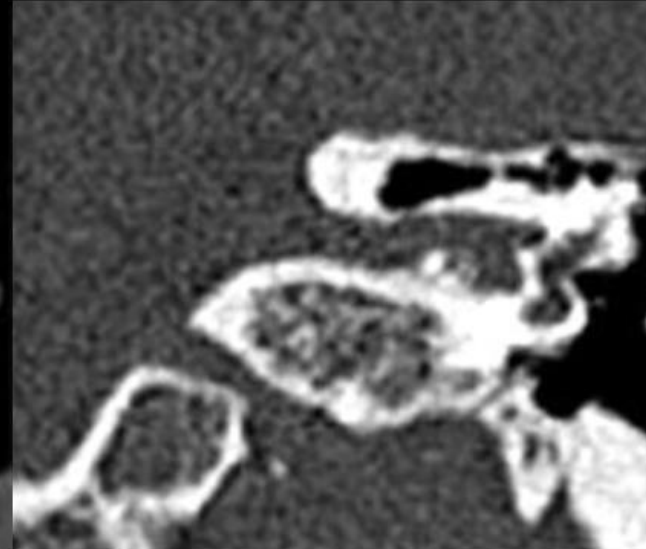

IAC Exostoses & Osteoma



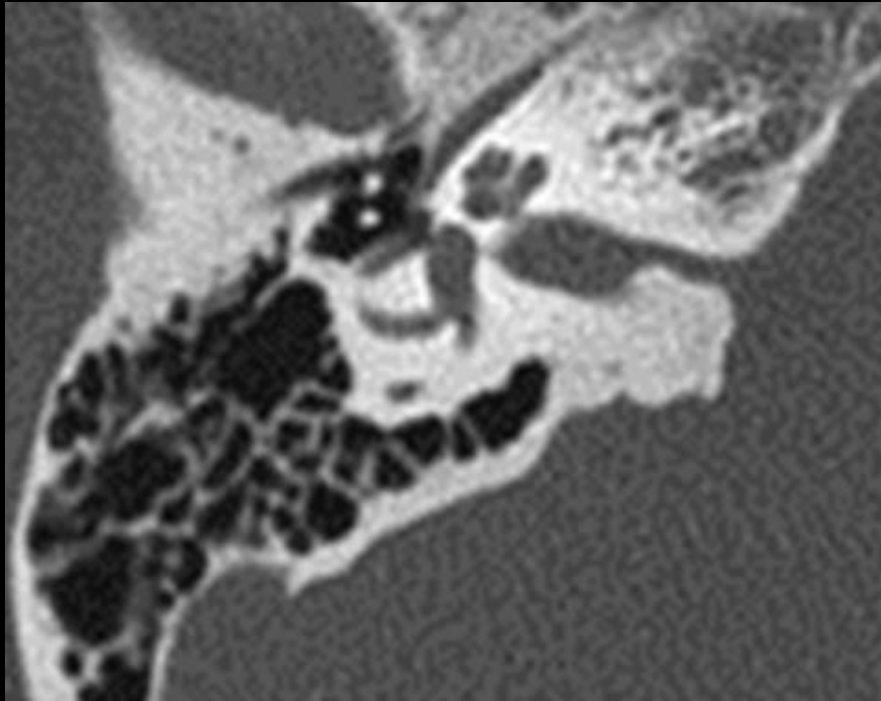

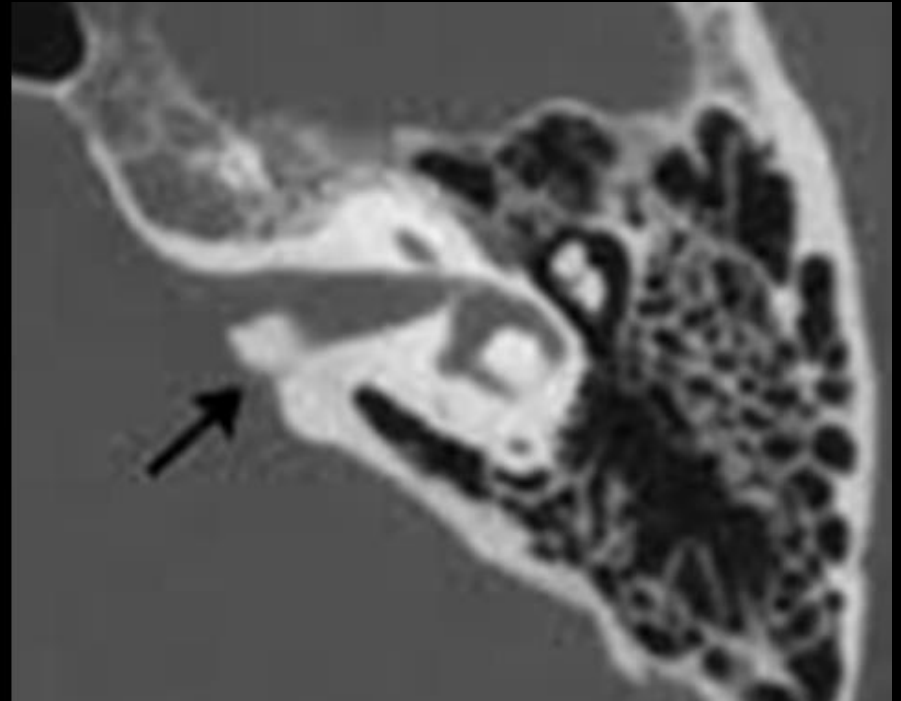

Metastasis



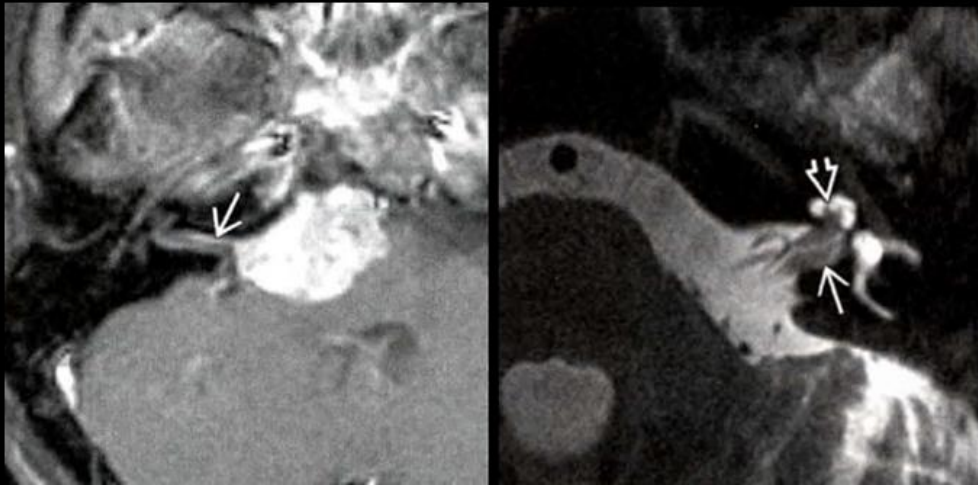

IAC Sarcoidosis

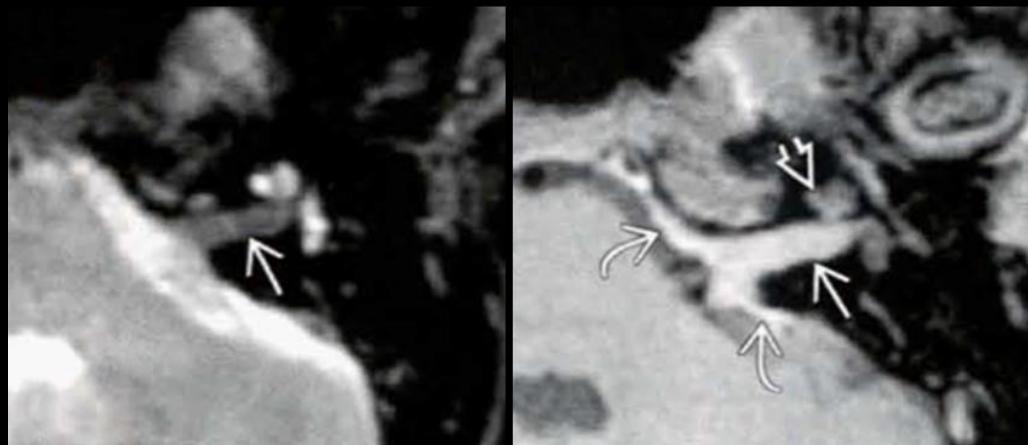

Superficial Siderosis

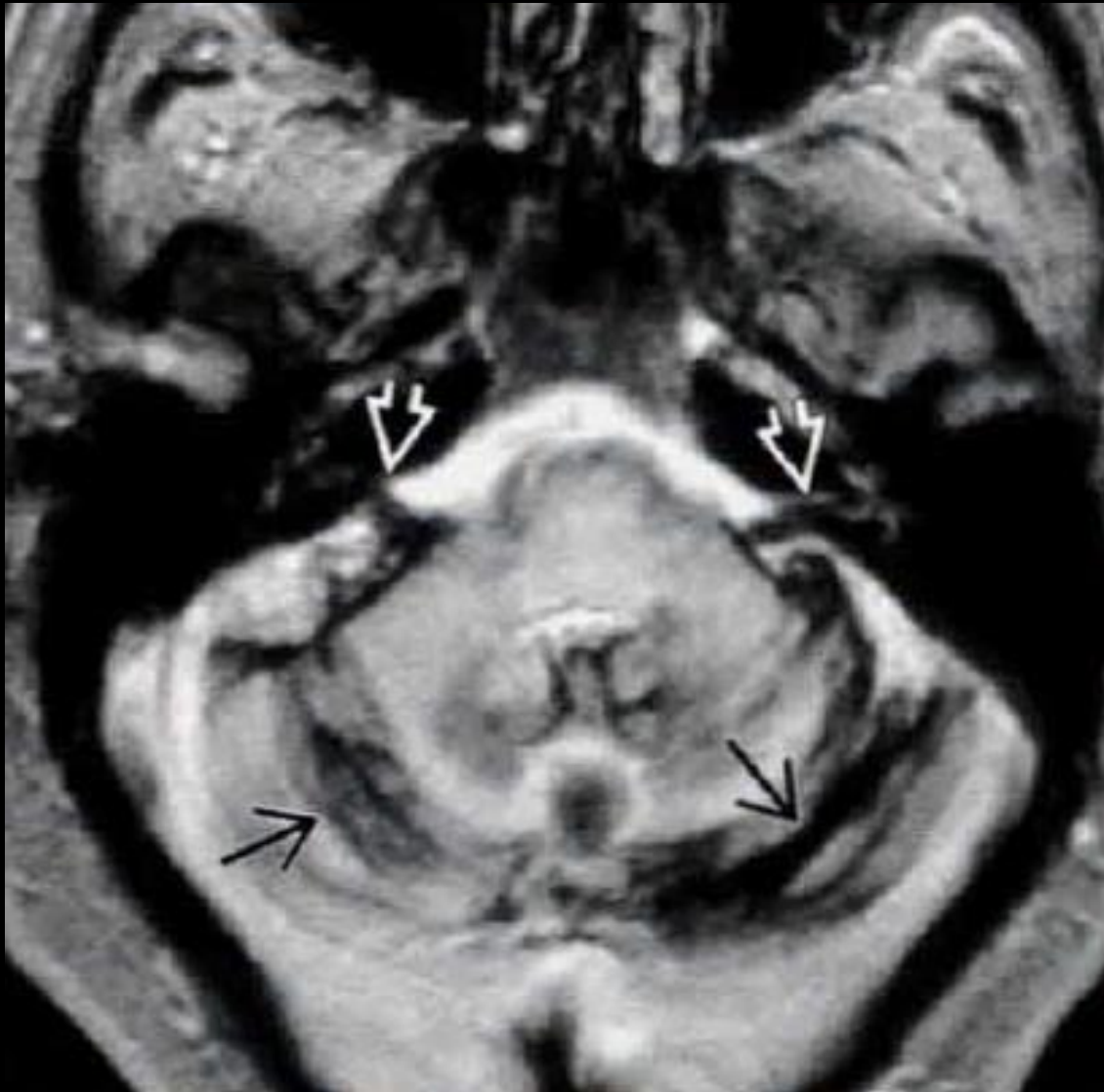

Vascular Lesions

VB Dolichoectasia

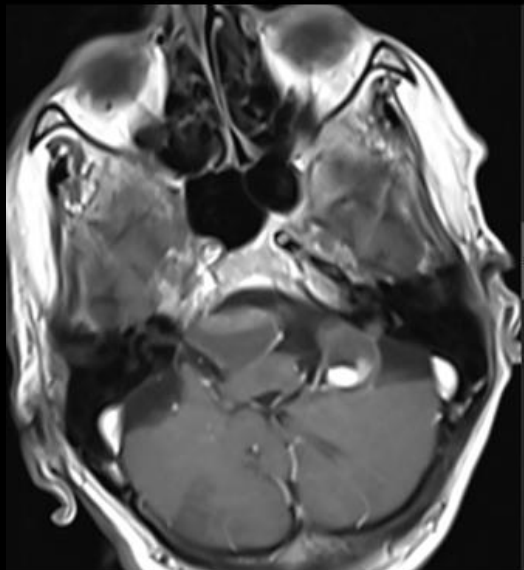

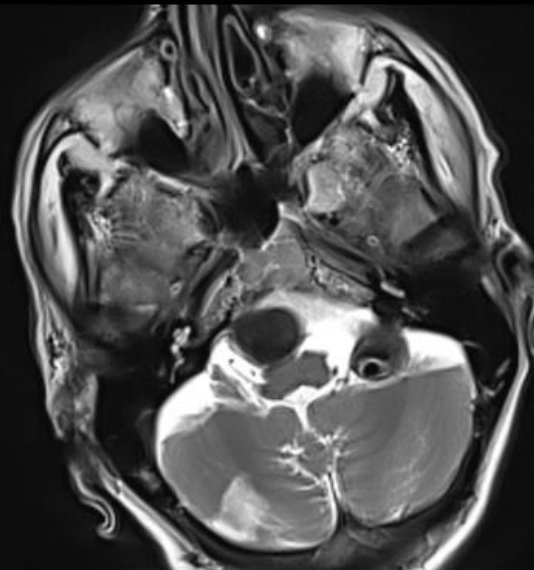

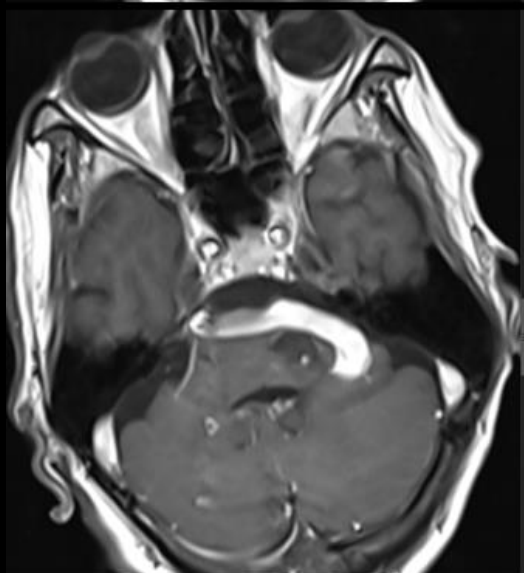

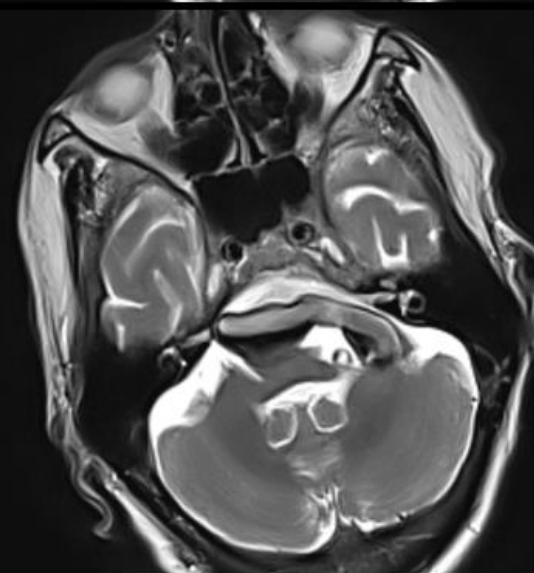

Partially thrombosed BA Aneurysm

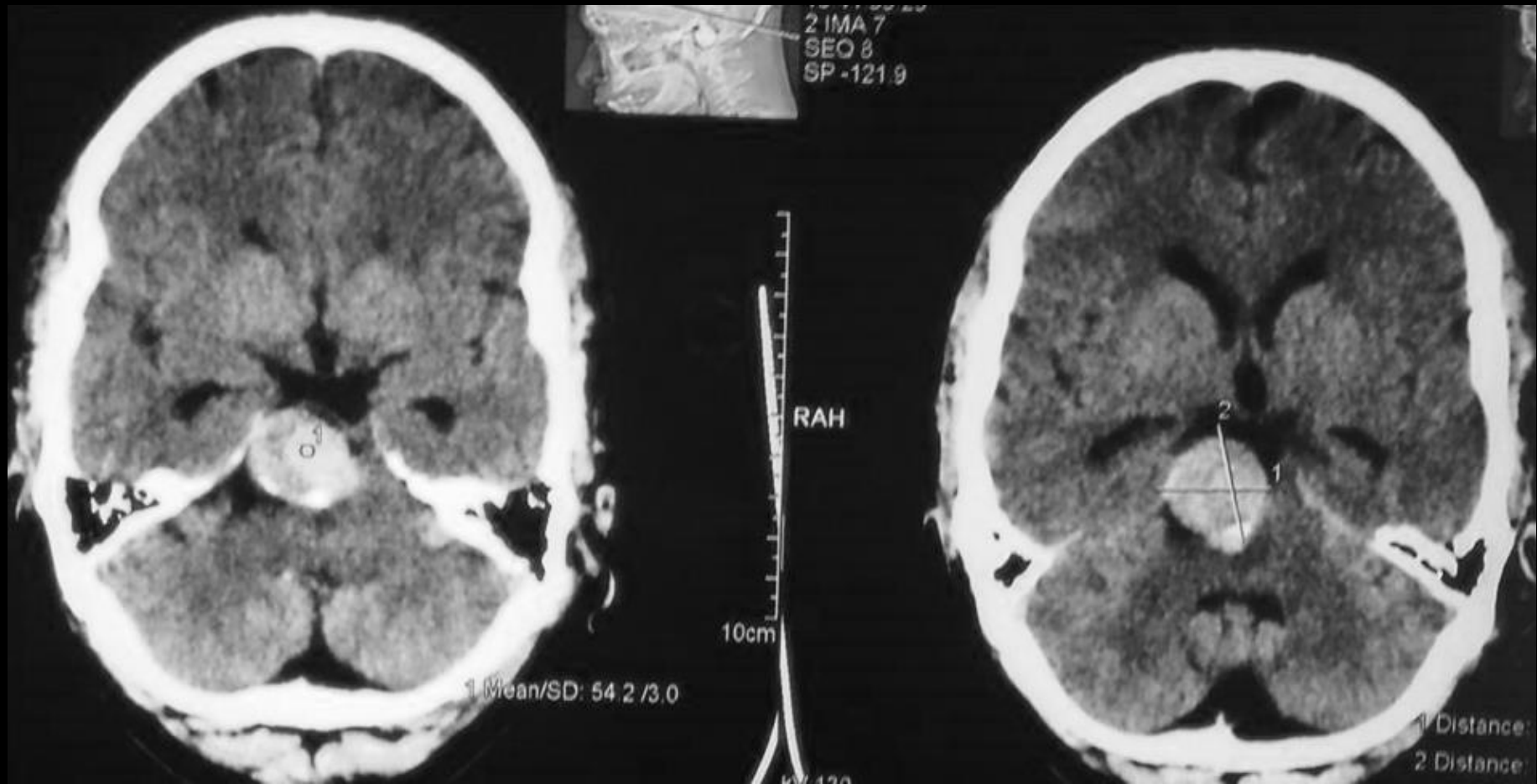

Vascular Impressions

VA PICA & FN



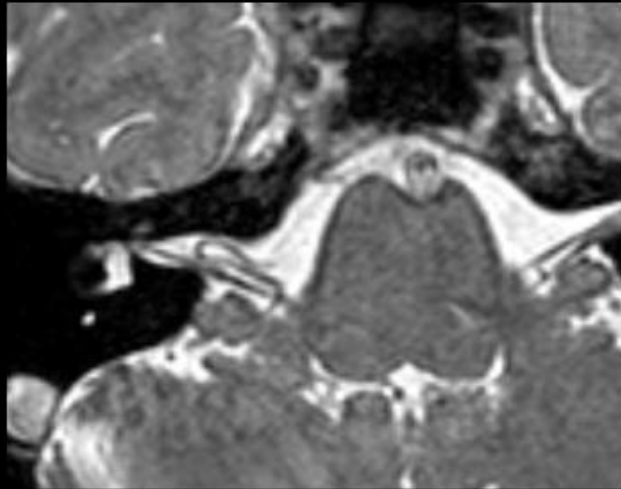

SCA & Trig. N.



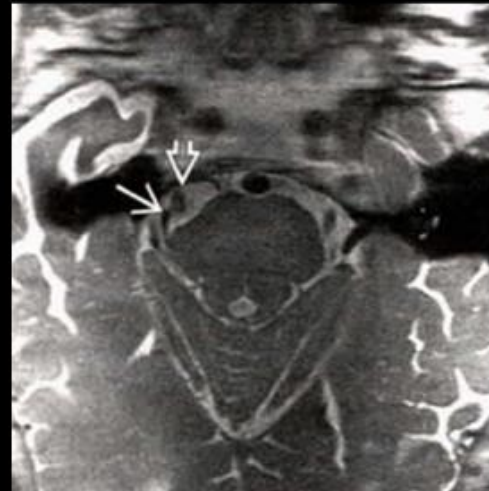

PICA & 9, 10 N



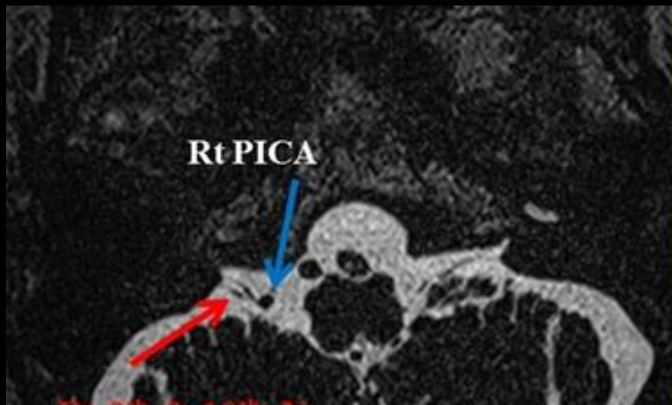

AICA & 11 N



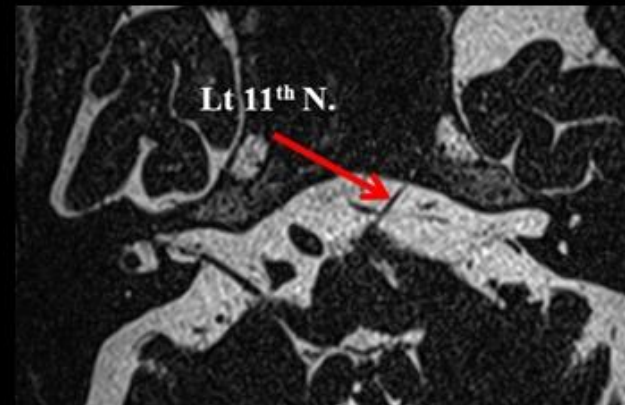

Summary

VC N. Schwannoma



Facial N. Schwannoma



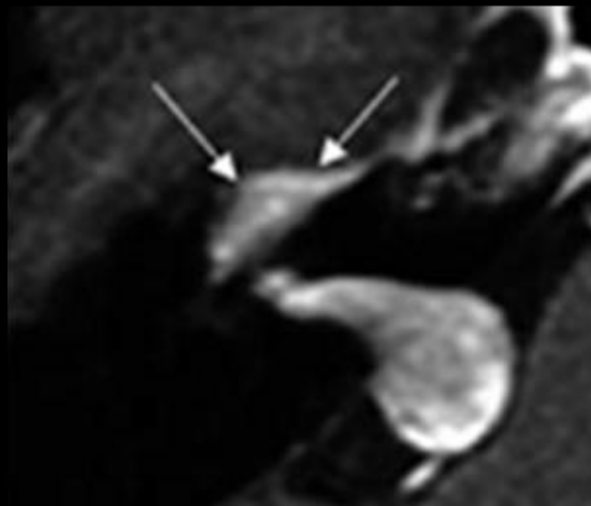

CPA Meningioma



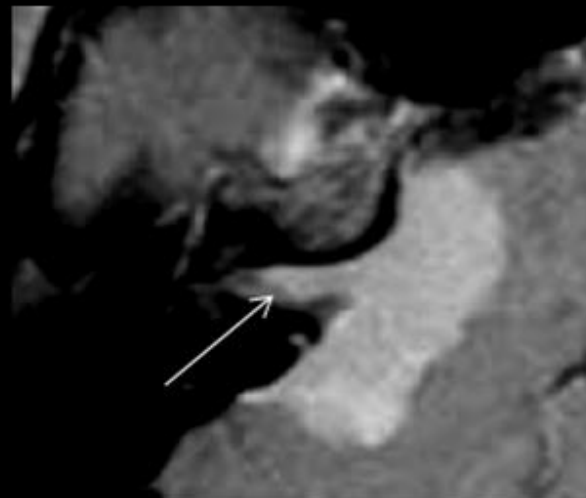

CPA Epidermoid



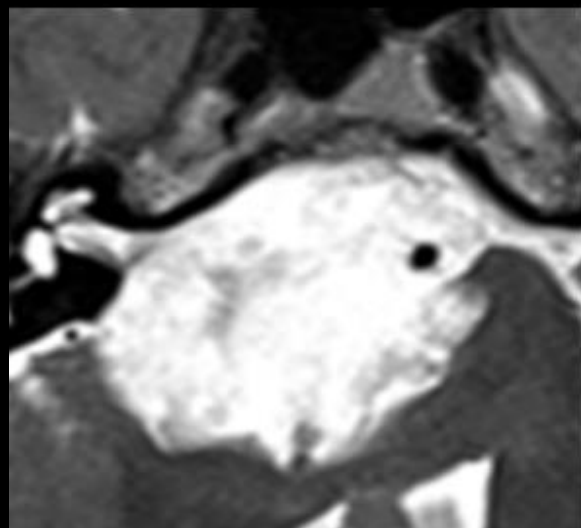

CPA Arachnoid



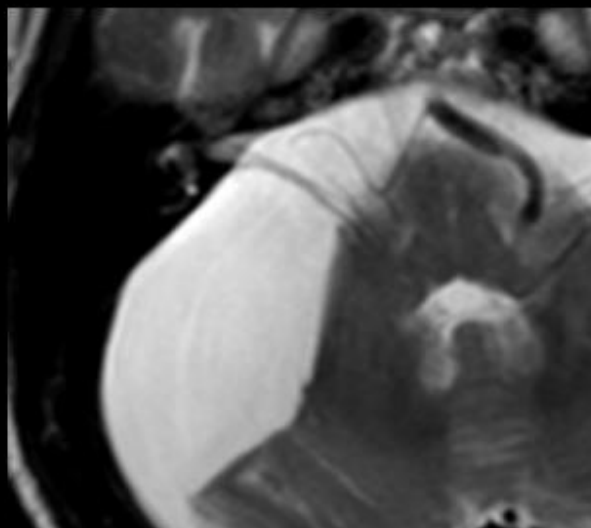

ES Tumor



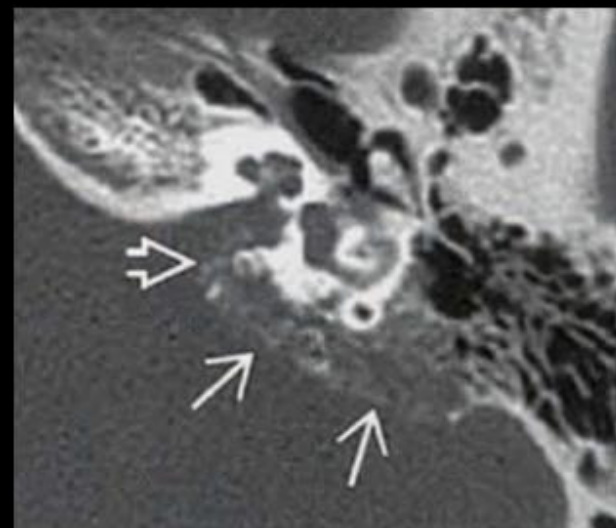

Ependymoma



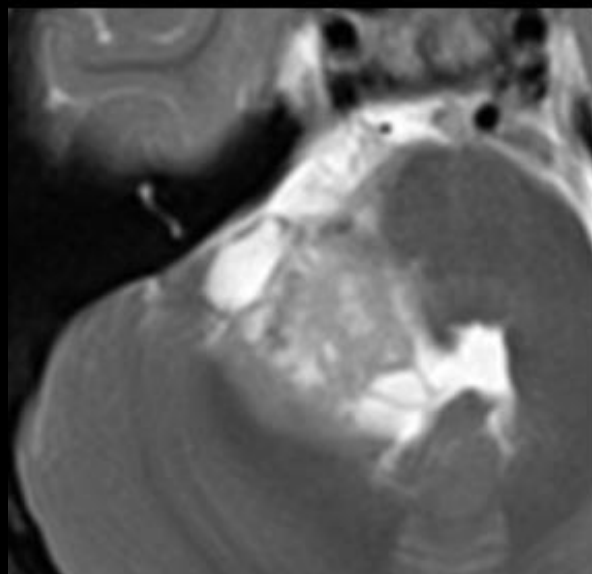

Mets



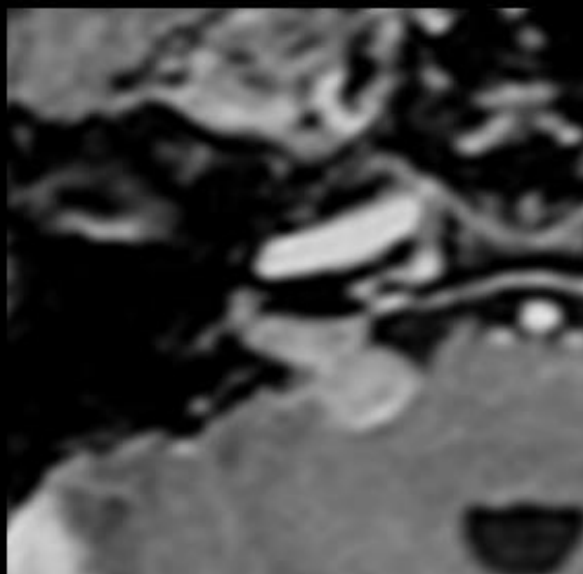

Lipoma



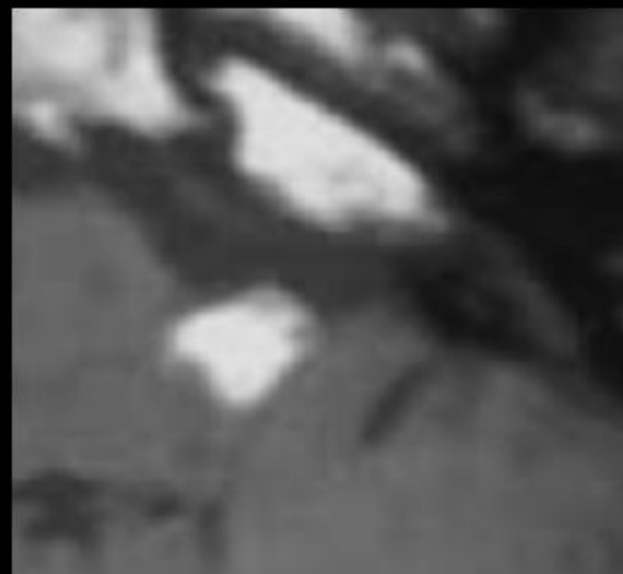

IAC Hemangioma



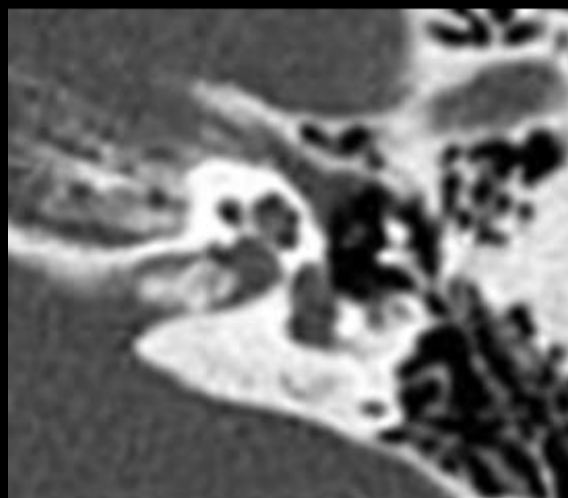

IAC Osteoma



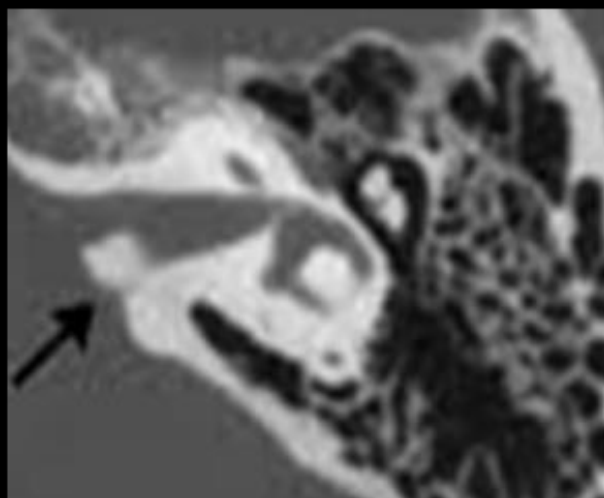

Sarcoidosis



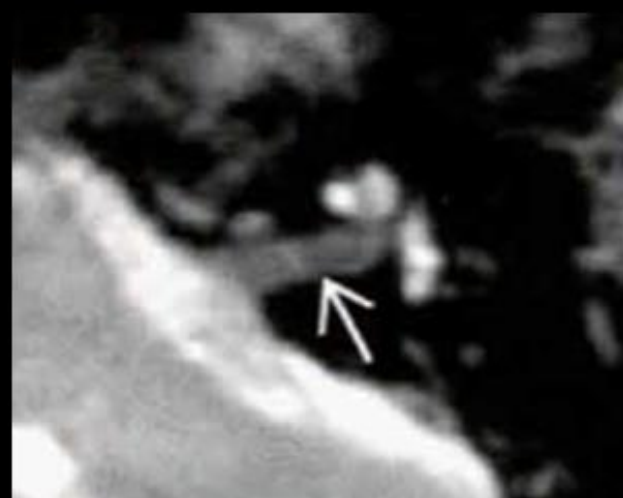

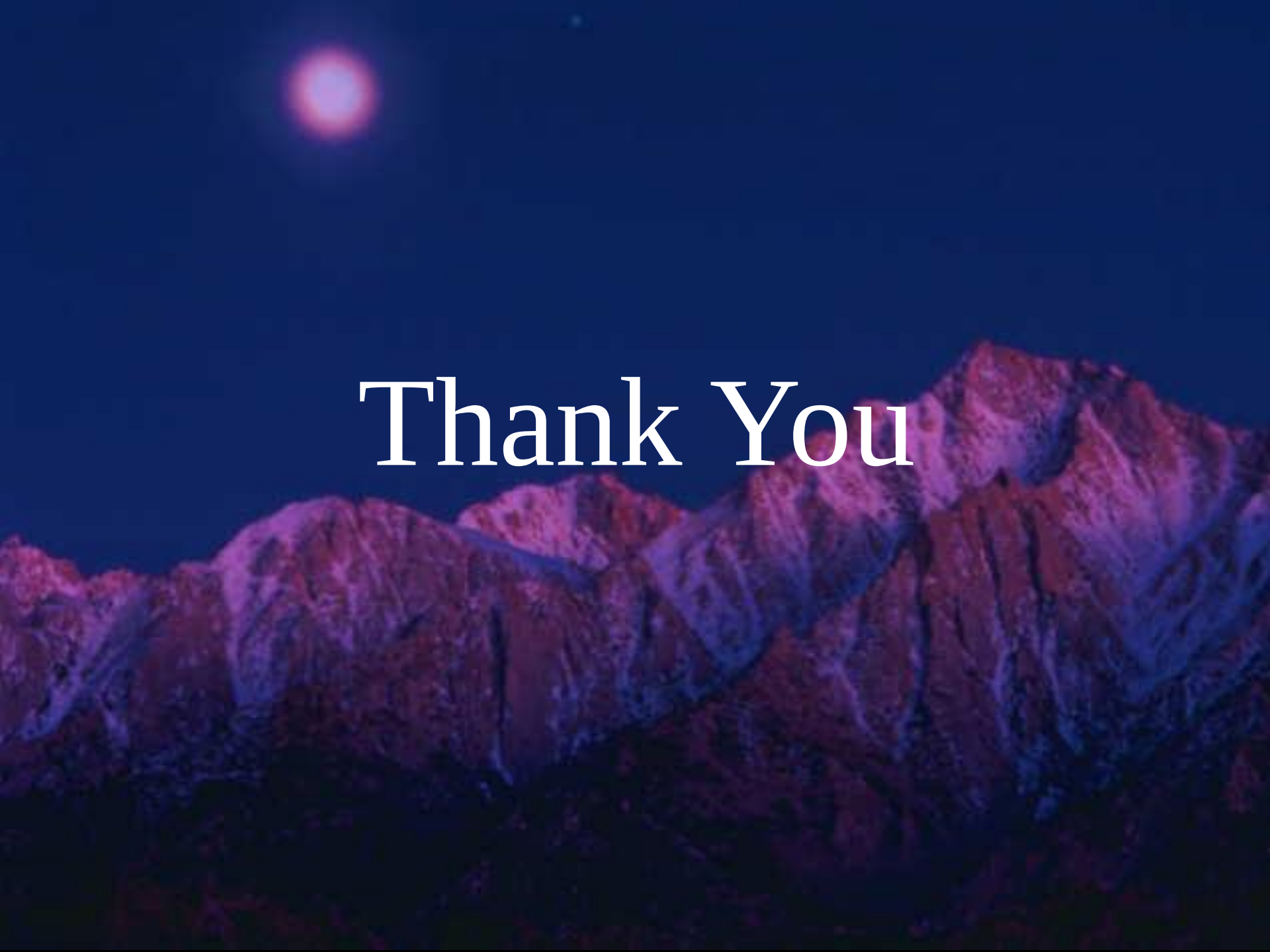

A night landscape featuring a full moon in a dark blue sky above a range of rugged, snow-capped mountains. The scene is illuminated with a cool, blue-toned light, giving it a serene and wintry feel.

Thank You